

Ophthalmic Photographers' Society 2022 Exhibit



OPHTHALMIC PHOTOGRAPHERS' SOCIETY
EYE IMAGING EXPERTS

Clinical Setting Photography





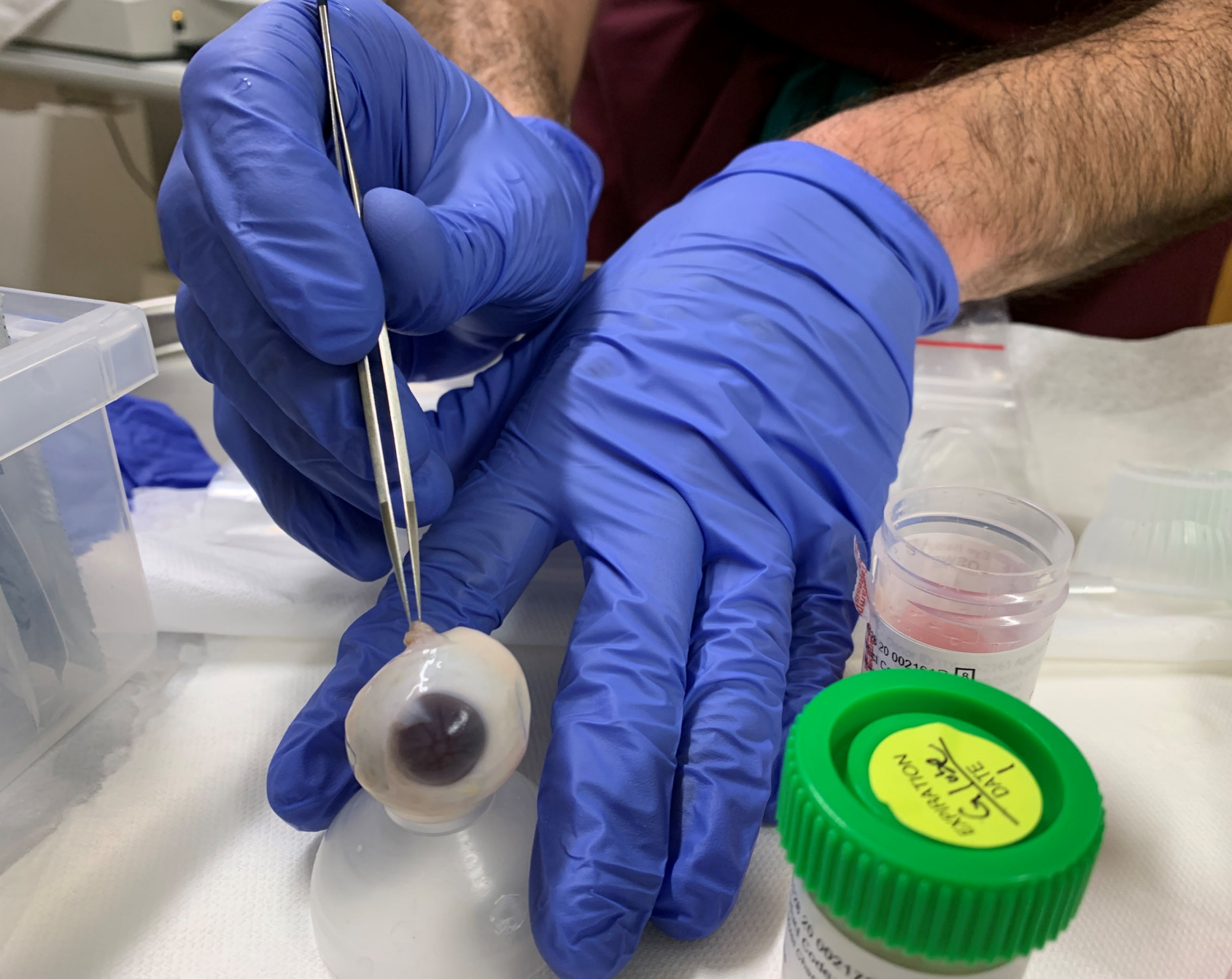

Gross Dissection

By: Denice Barsness

California Pacific Medical
Center Dept. of
Ophthalmology

Composite



Retinal Detachment with GRT

By: John Leo
Rajan Eye Care
Hospital Pvt Ltd

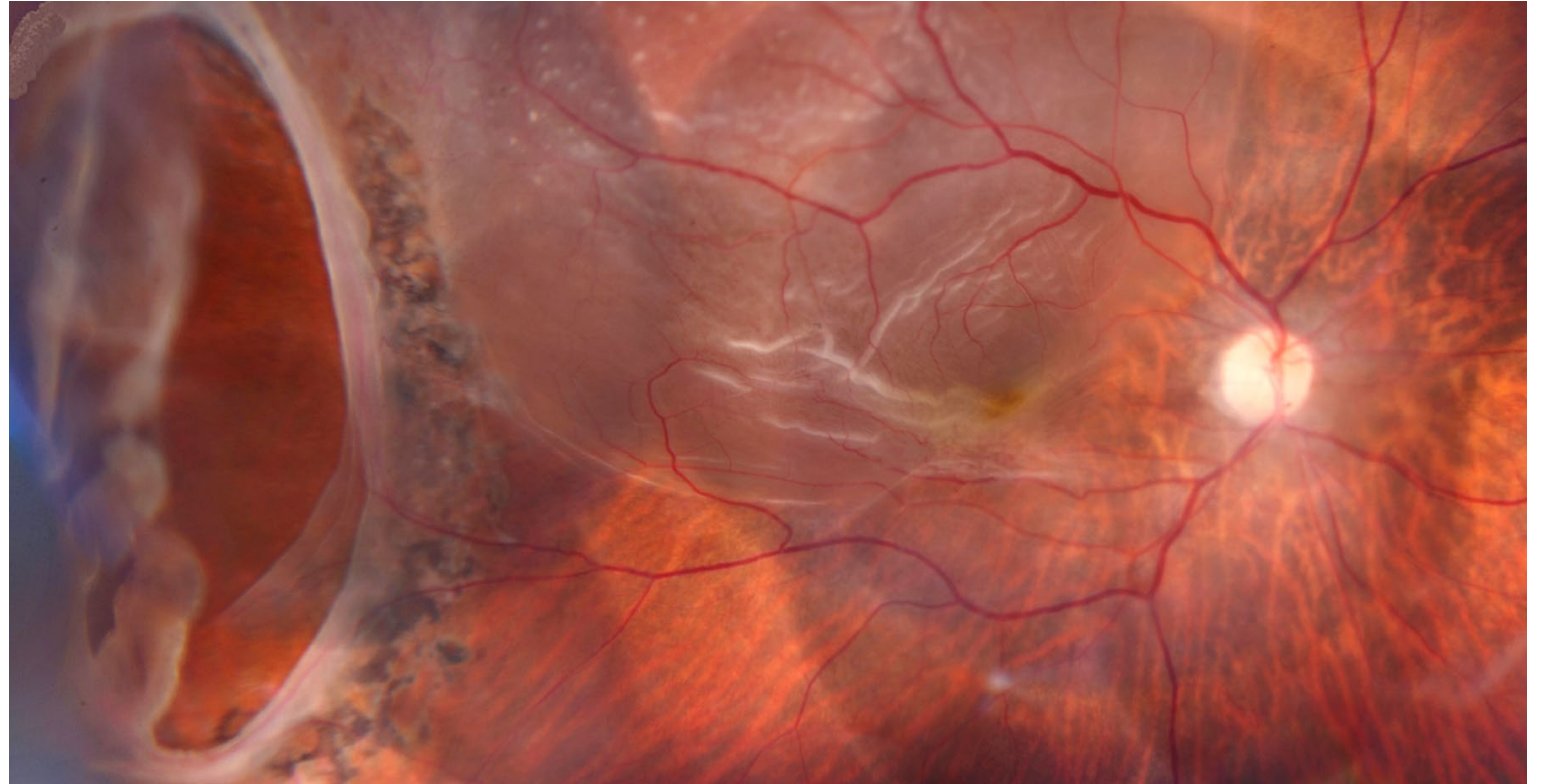

Crao

By: Sarah L. Skiles

University of Iowa
Hospitals and Clinics





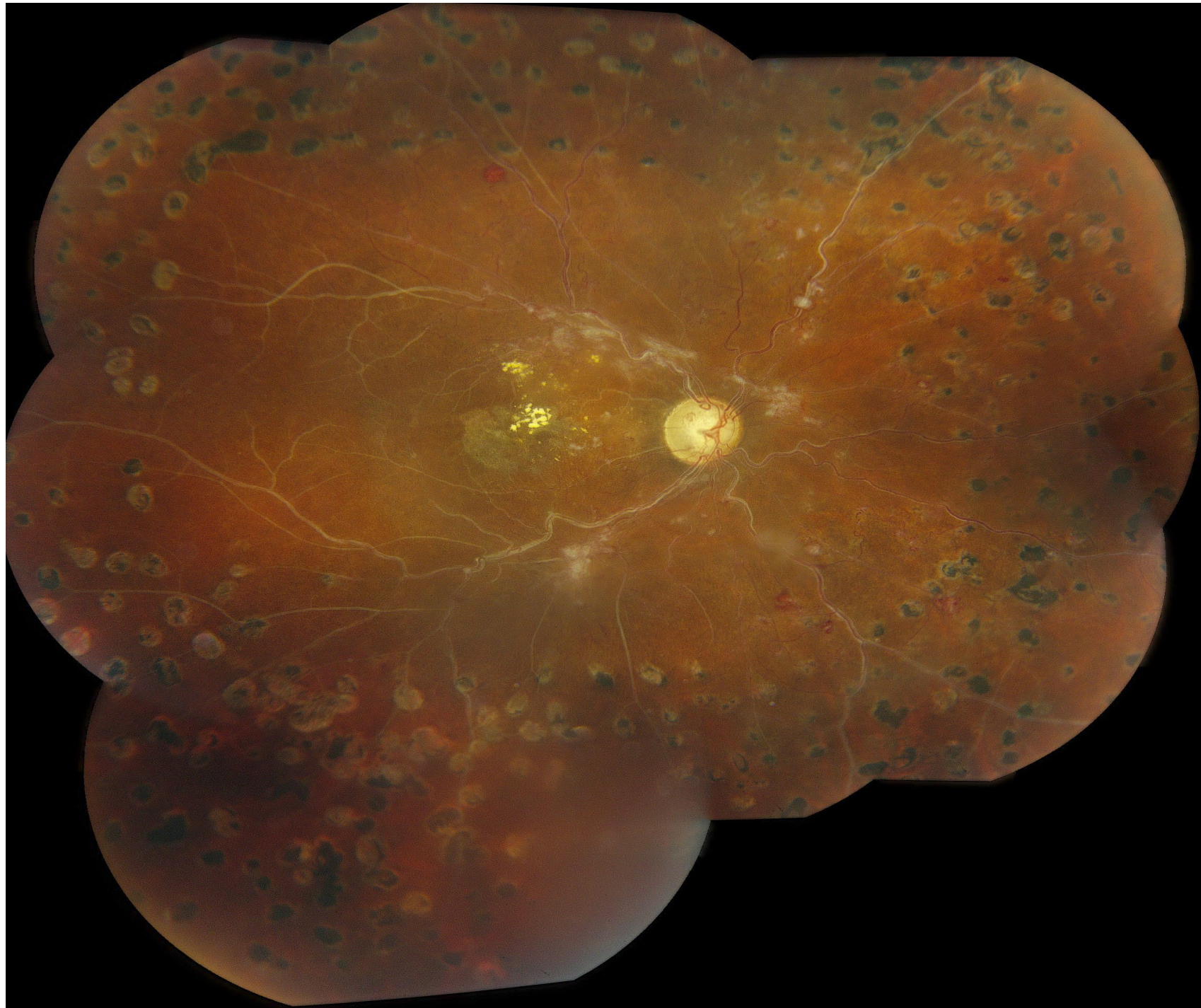

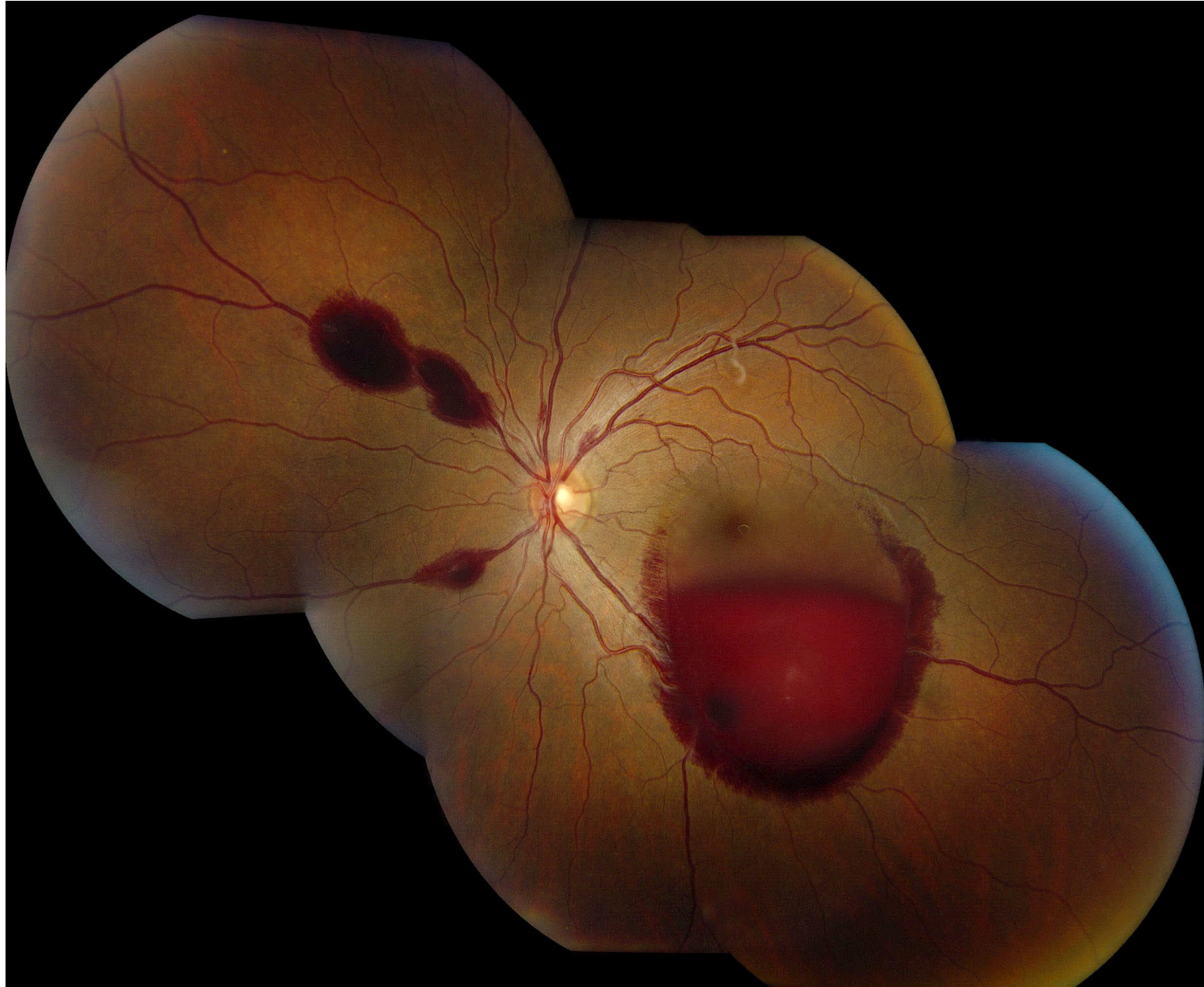

**Boat Shaped
Hemorrhage**
By: Sarah L. Skiles
University of Iowa
Hospitals and Clinics



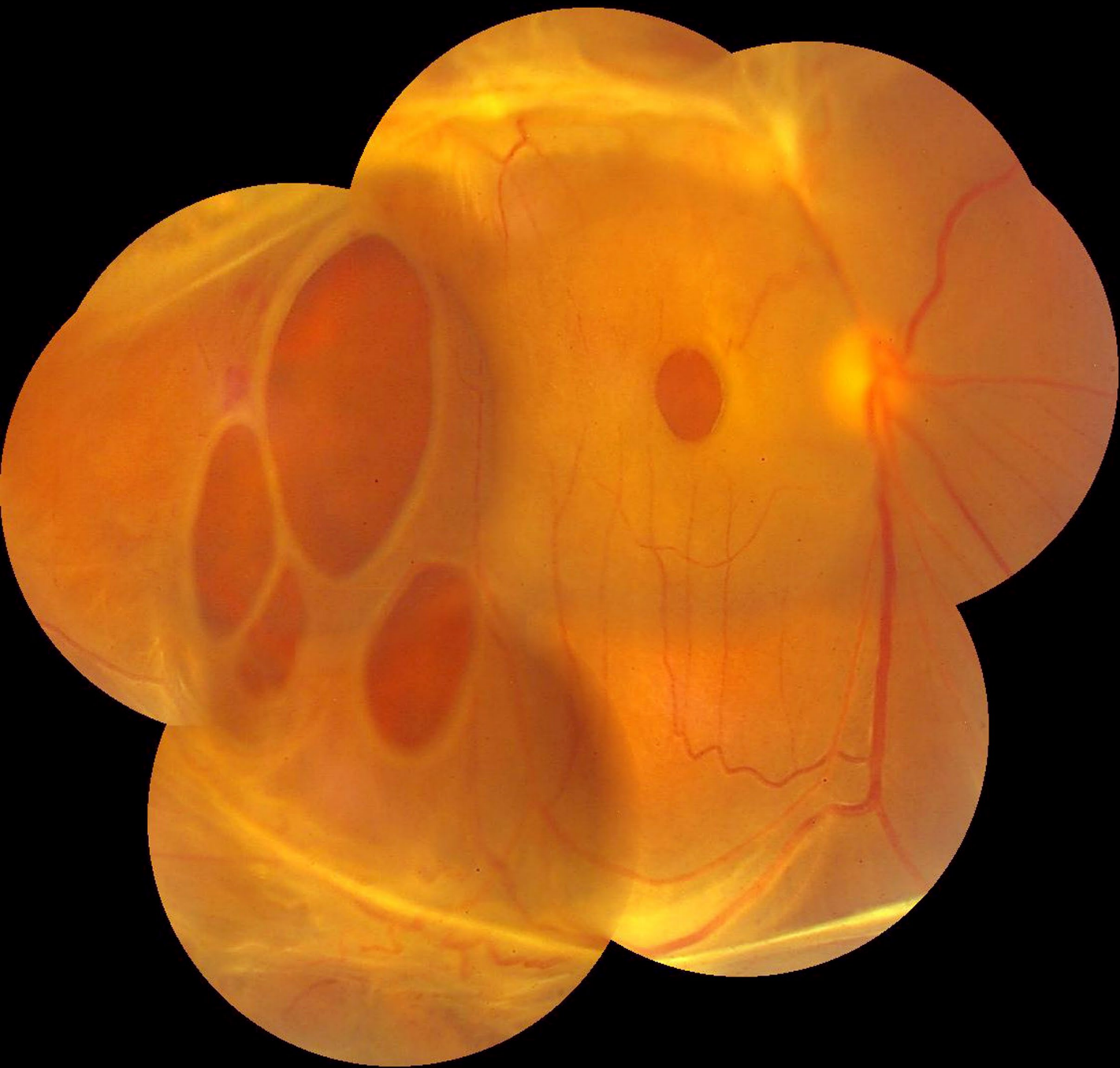

Retinal Detachment with Multiple Retinal Holes

By: John Leo
Rajan Eye Care Hospital
Pvt Ltd

Corneal Endothelial Photography



Moon Craters (Corneal Guttata)

By: Prasanna Venkatesh
Ramesh
Mahathma Eye Hospital
Private Limited

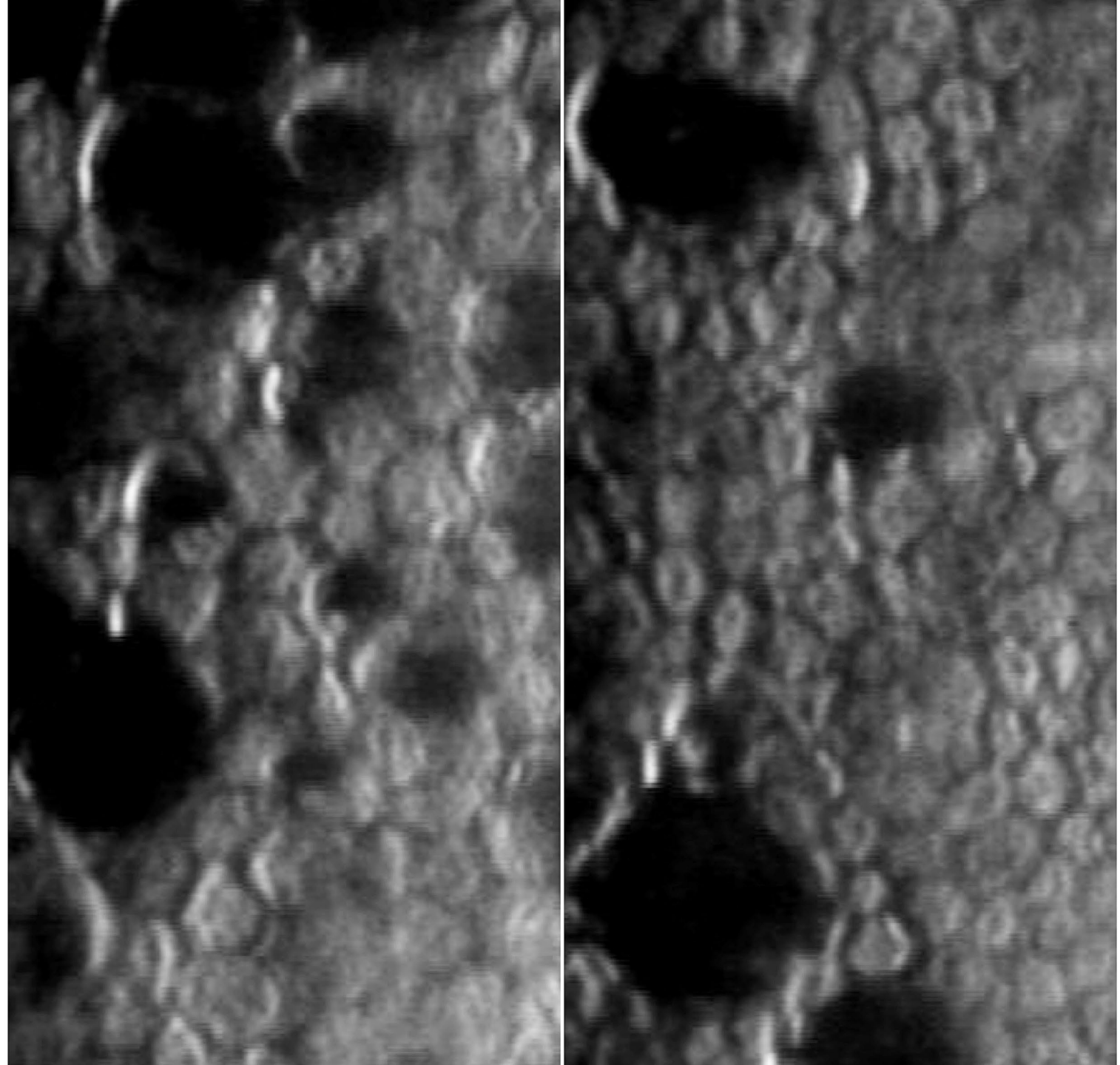

Cross Categories



Racemose Hemangioma

By: Darrin A Landry, CRA, OCT-C
Eyecare Medical Group



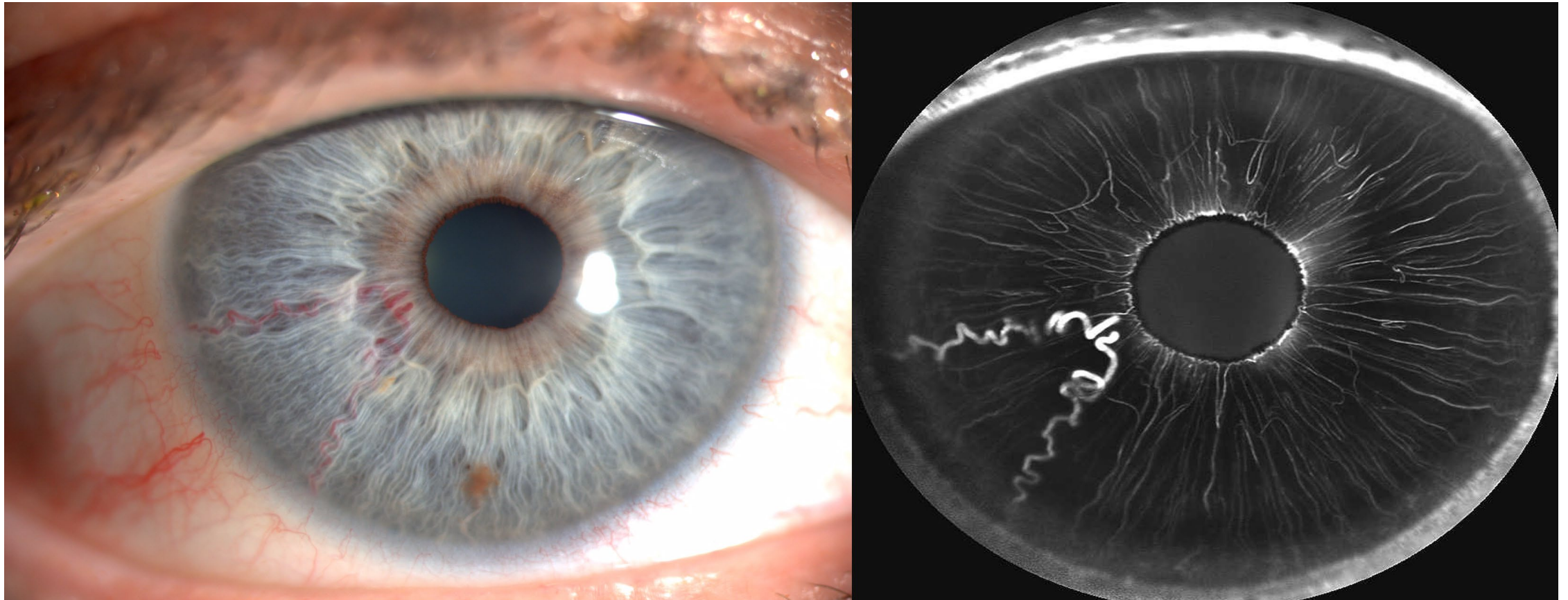

Crao

By: Sarah L. Skiles
University of Iowa
Hospitals and Clinics



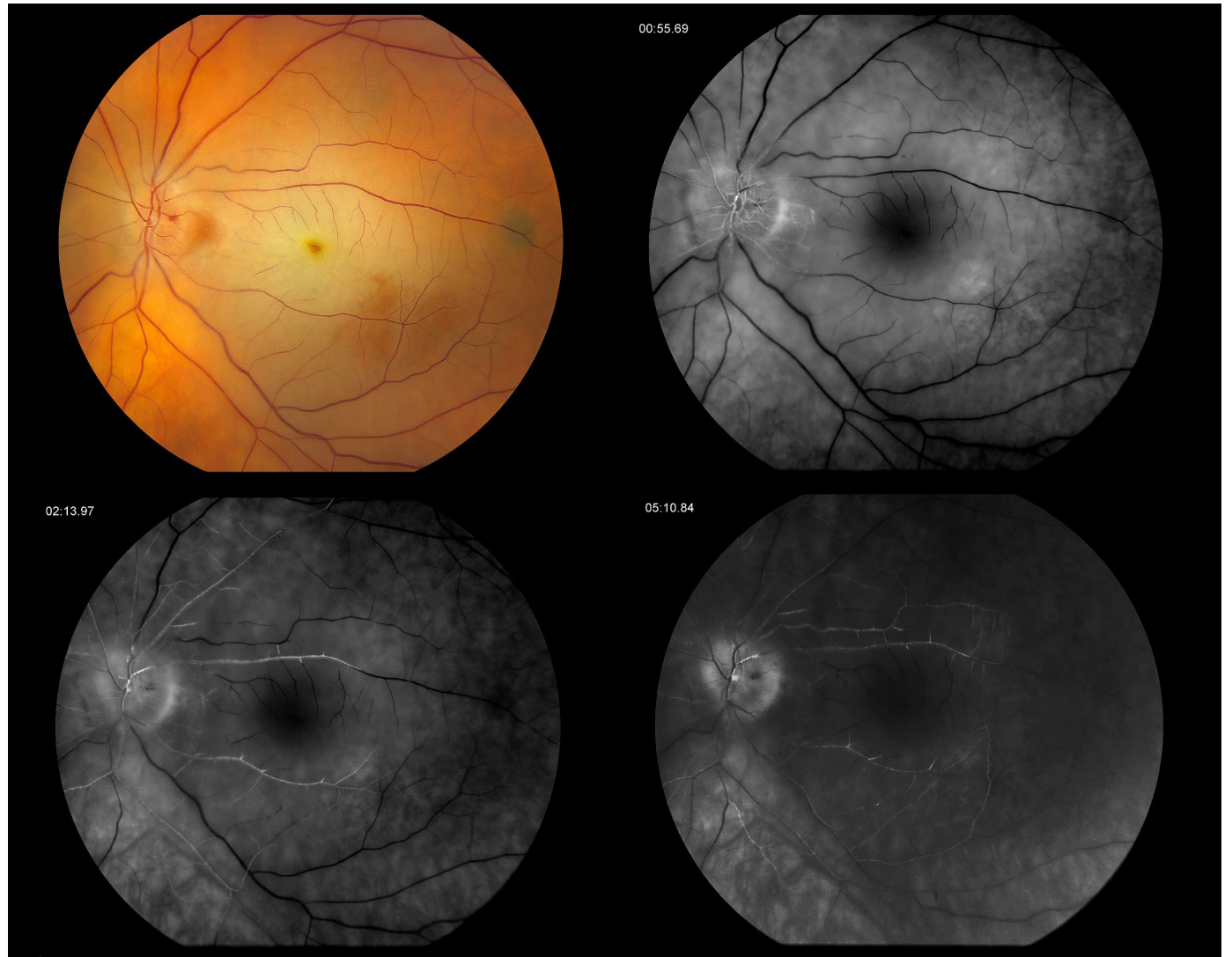

Retinoschisis

By: Sean Grout, OCT-C
UNC Hospital





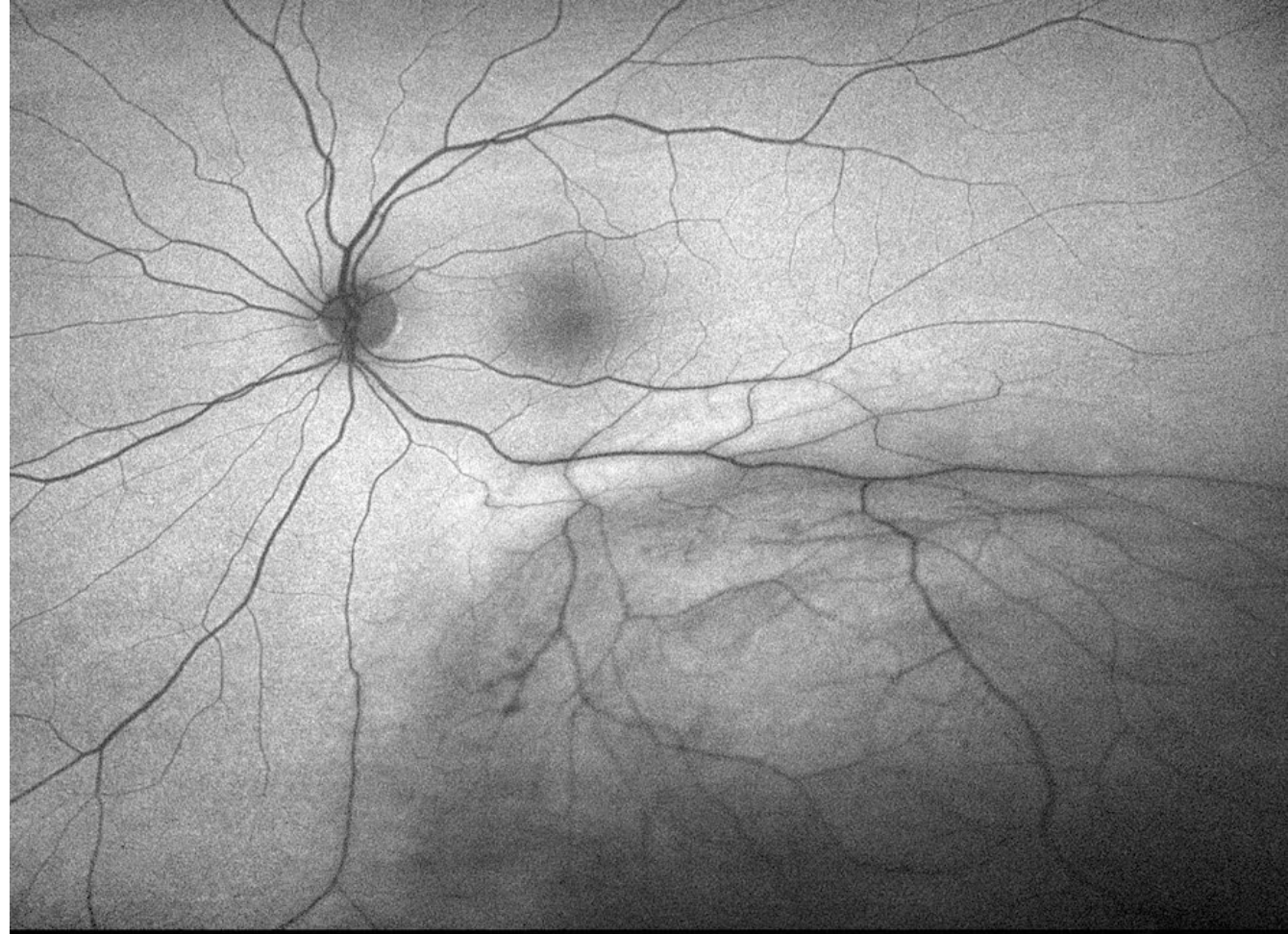

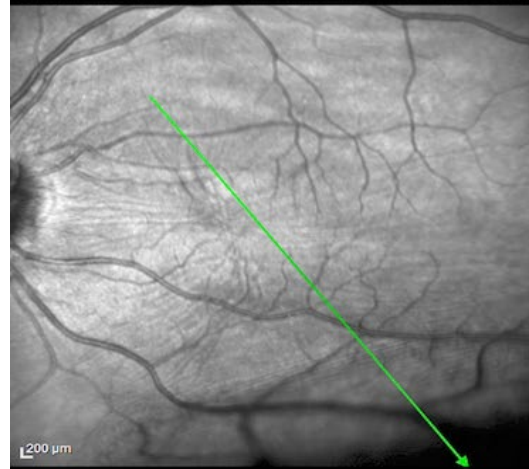

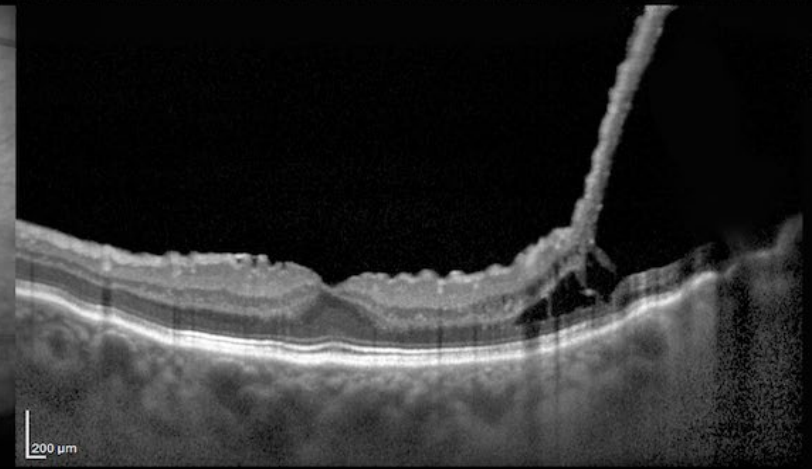

Optic Disc Atrophy

By: Sarah L. Skiles
University of Iowa
Hospitals and
Clinics



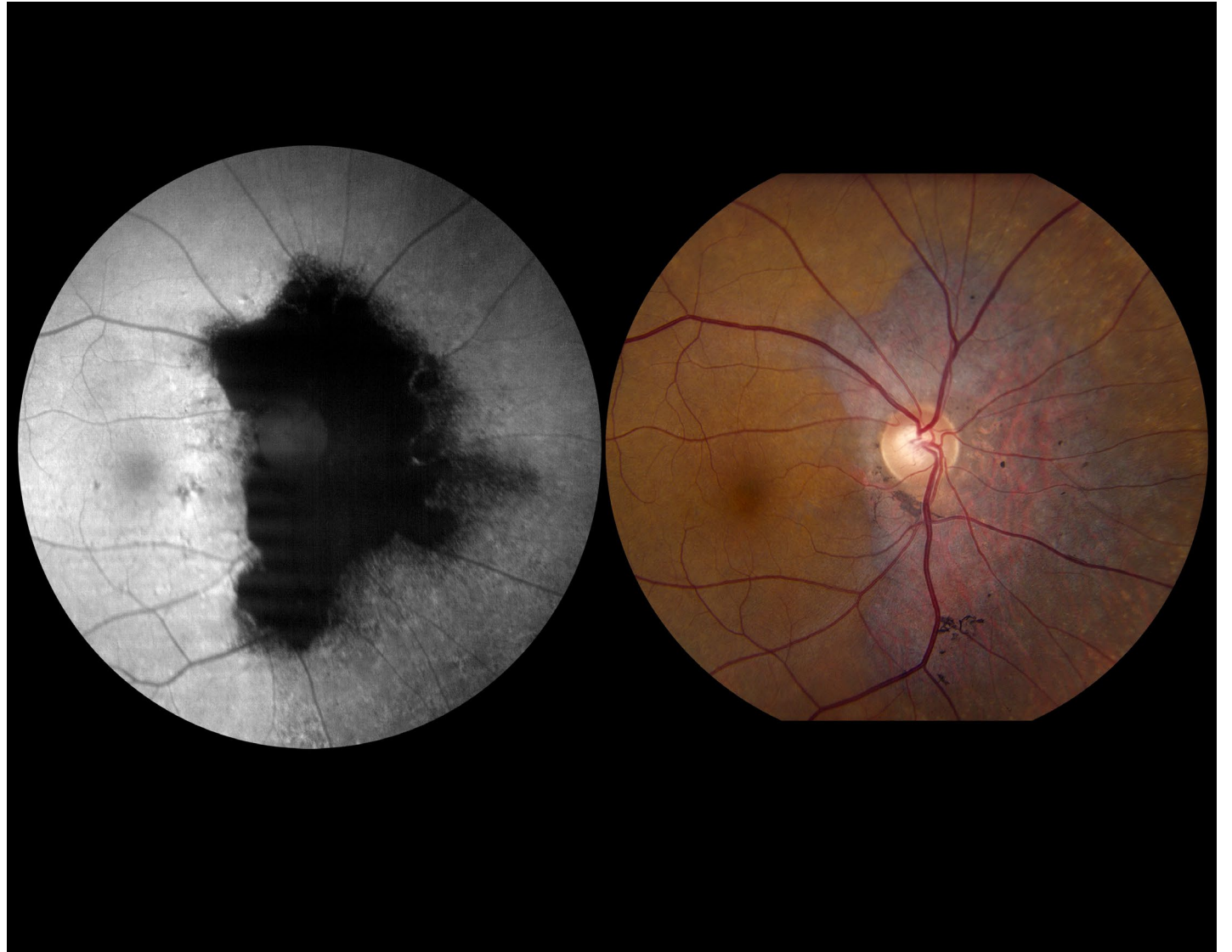

External Photography

Before and after K-Pro Removal

By: Sarah S. Skiles
University of
Iowa Hospitals
and Clinics





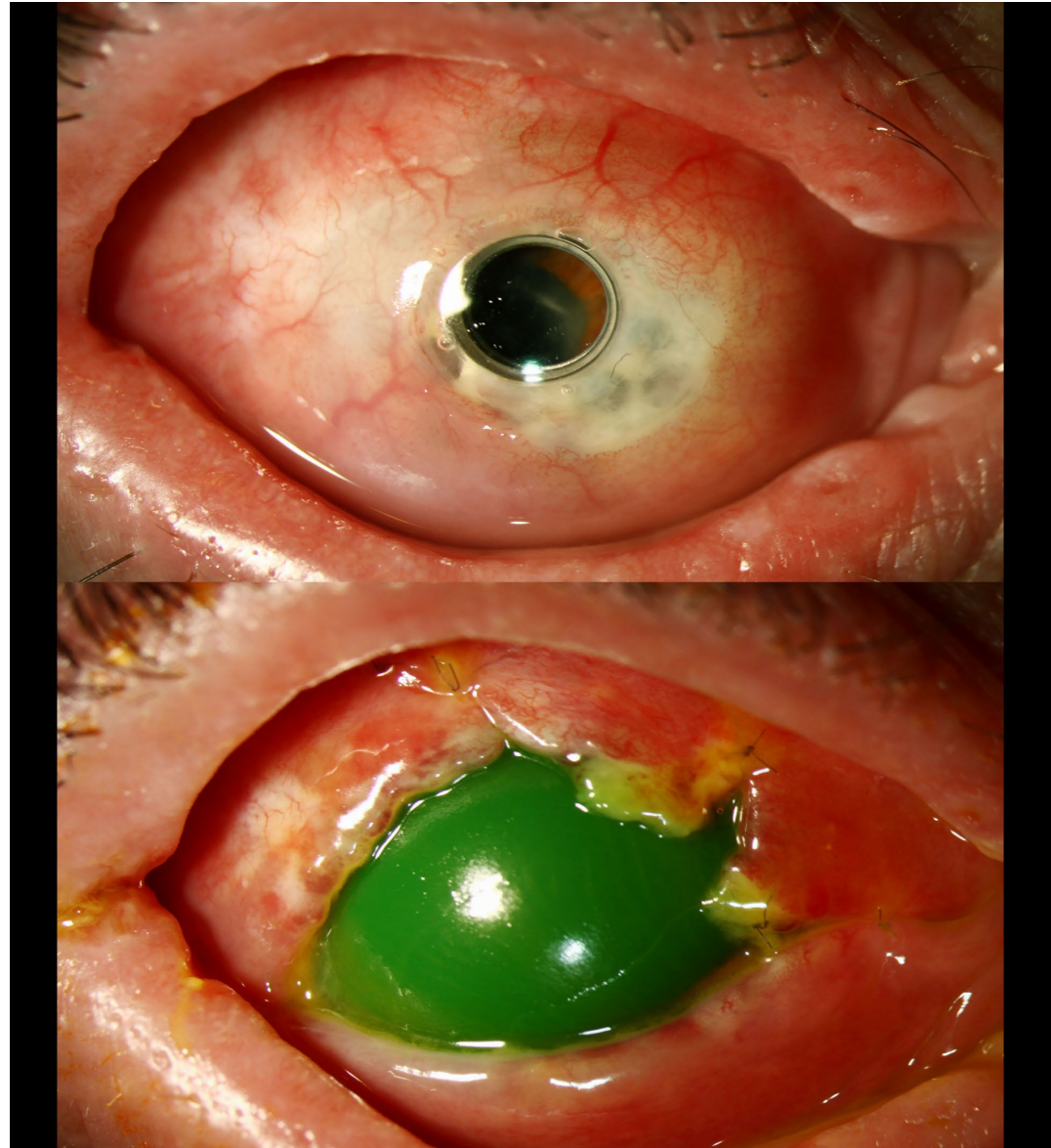

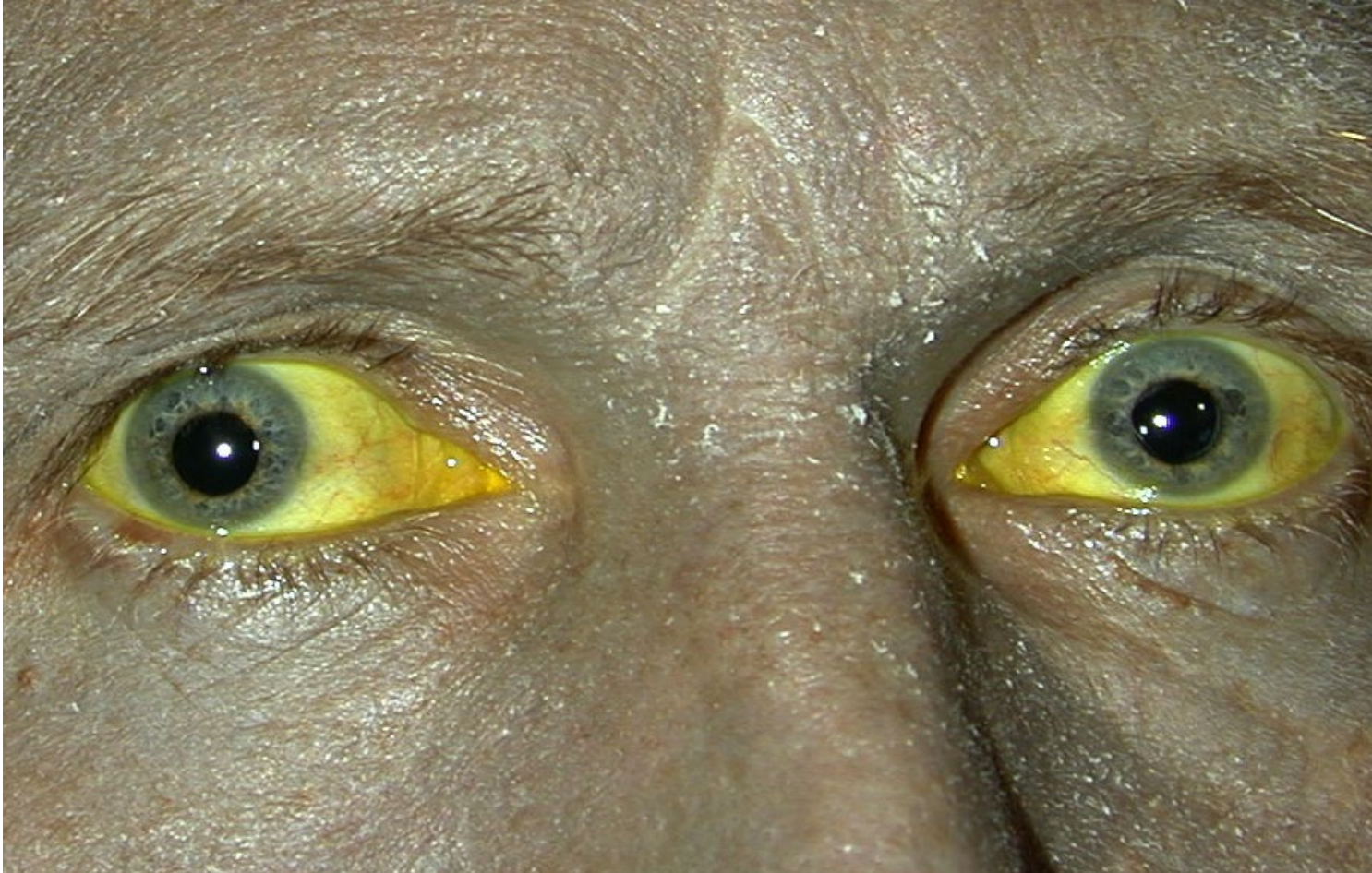

Argyrosis

By: Denice Barsness

**California Pacific
Medical Center Dept.
of Ophthalmology**

Fluorescein Angiography

Diabetic Macular Edema with Non- Proliferative Diabetic Retinopathy

By: Denice Barsness
California Pacific
Medical Center Dept. of
Ophthalmology





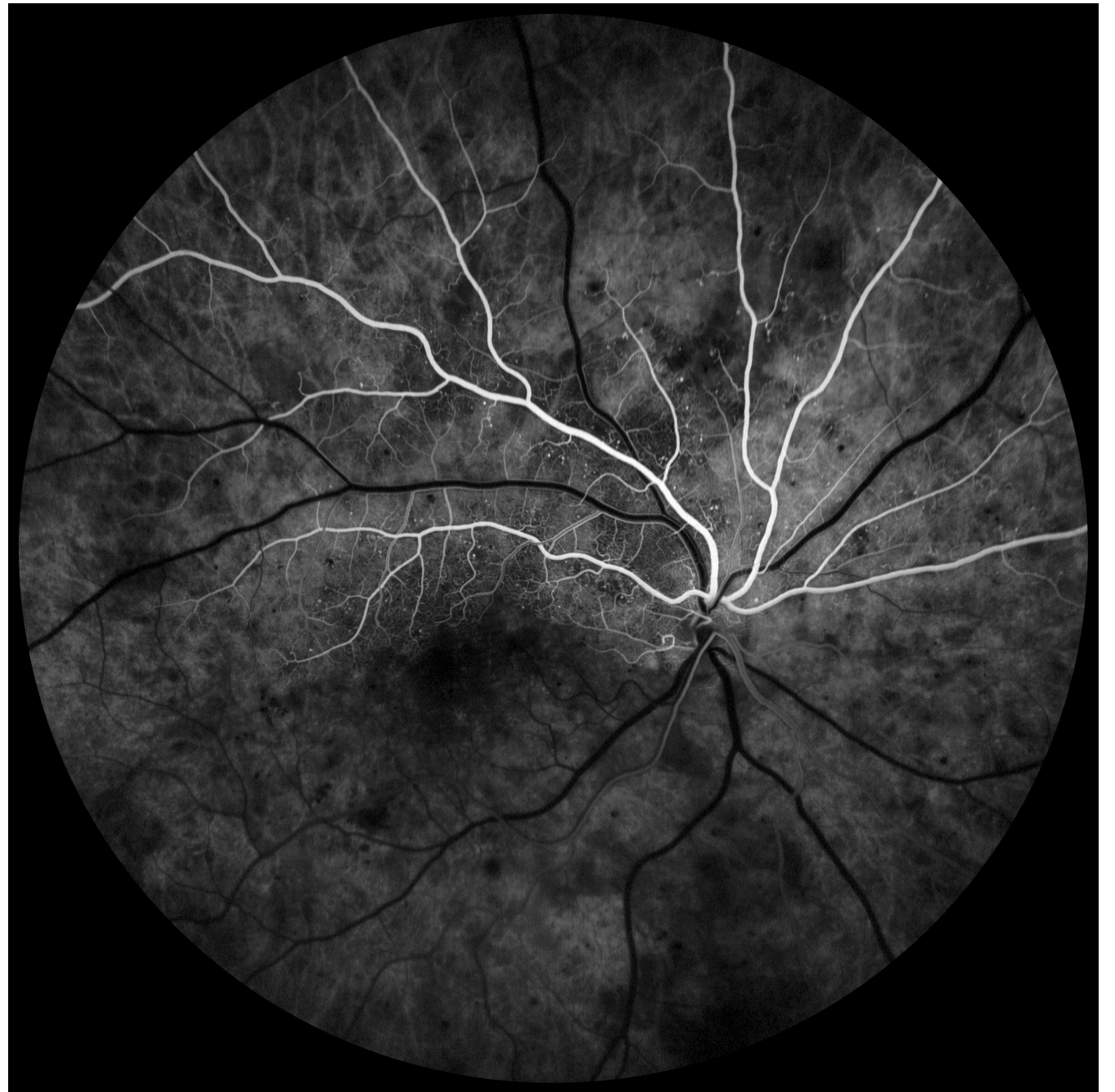

00:27.160

MERG
Health



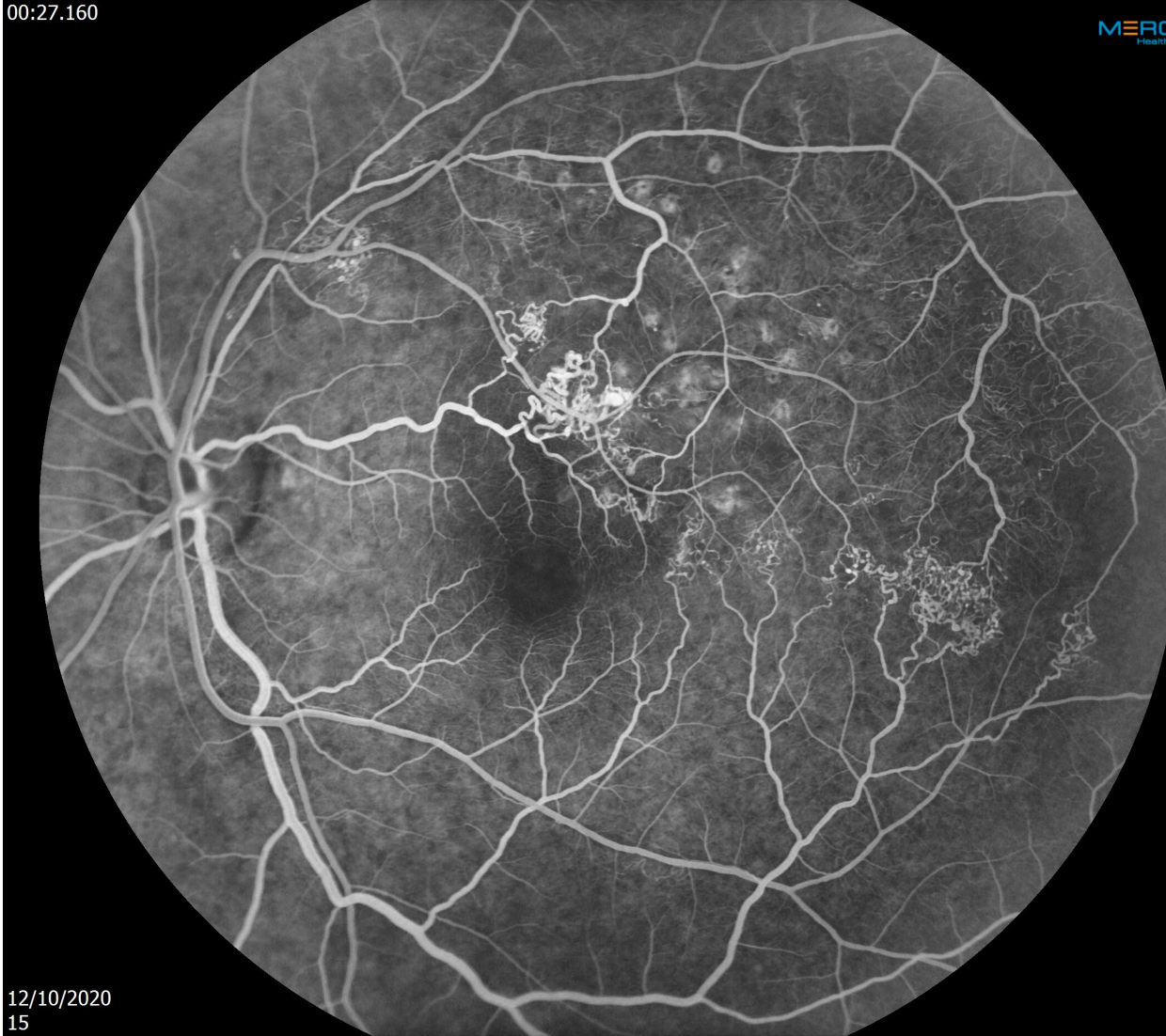

12/10/2020
15

BRVO (?HTN)
By: Shruthy Vaishali
Ramesh
Mahathma Eye Hospital
Private Limited



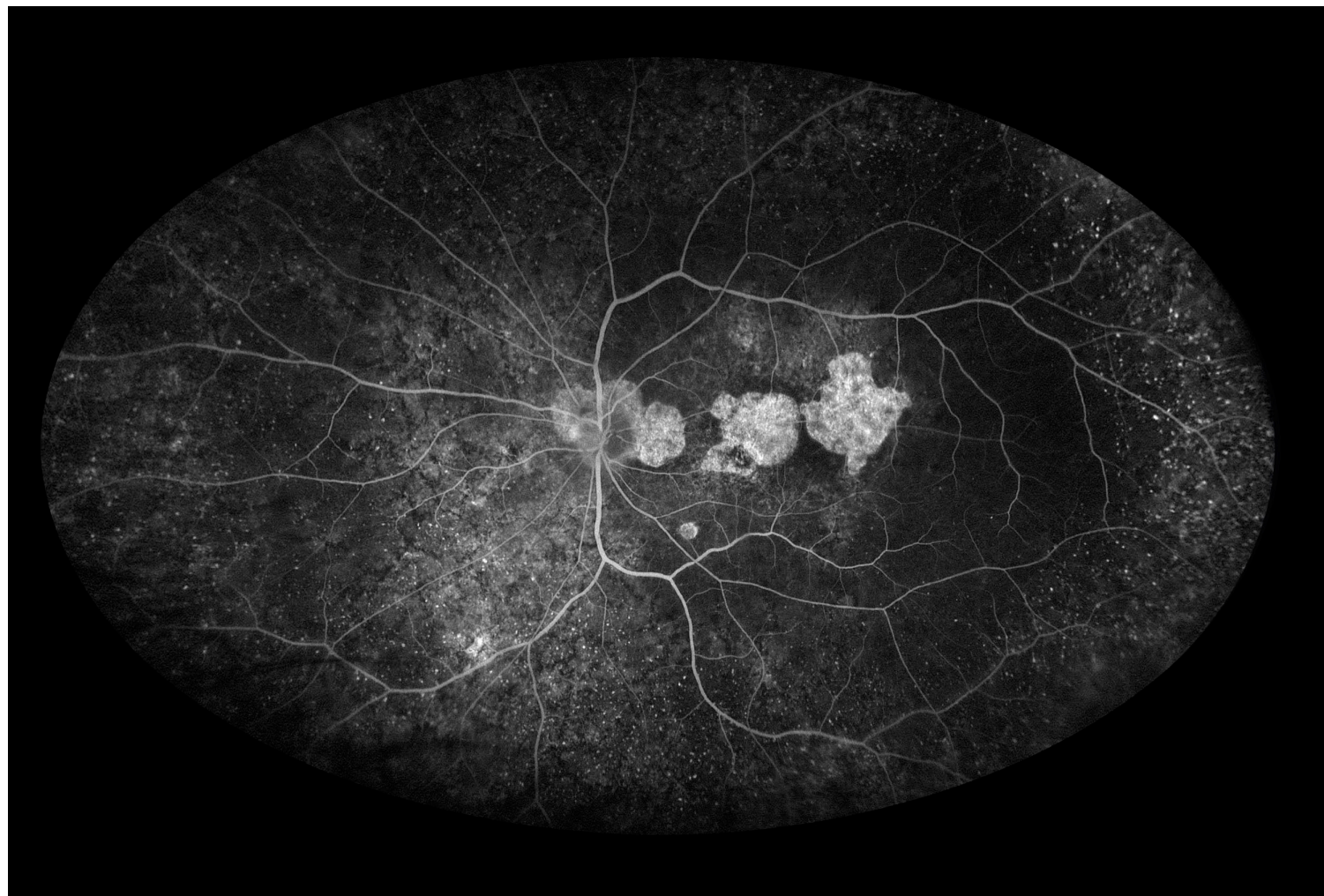

Tubercular Serpiginous-like Choroiditis

By: Sara Ash
Kresge Eye
Institute



Florid PDR

By: Denice Barsness
California Pacific
Medical Center Dept.
of Ophthalmology



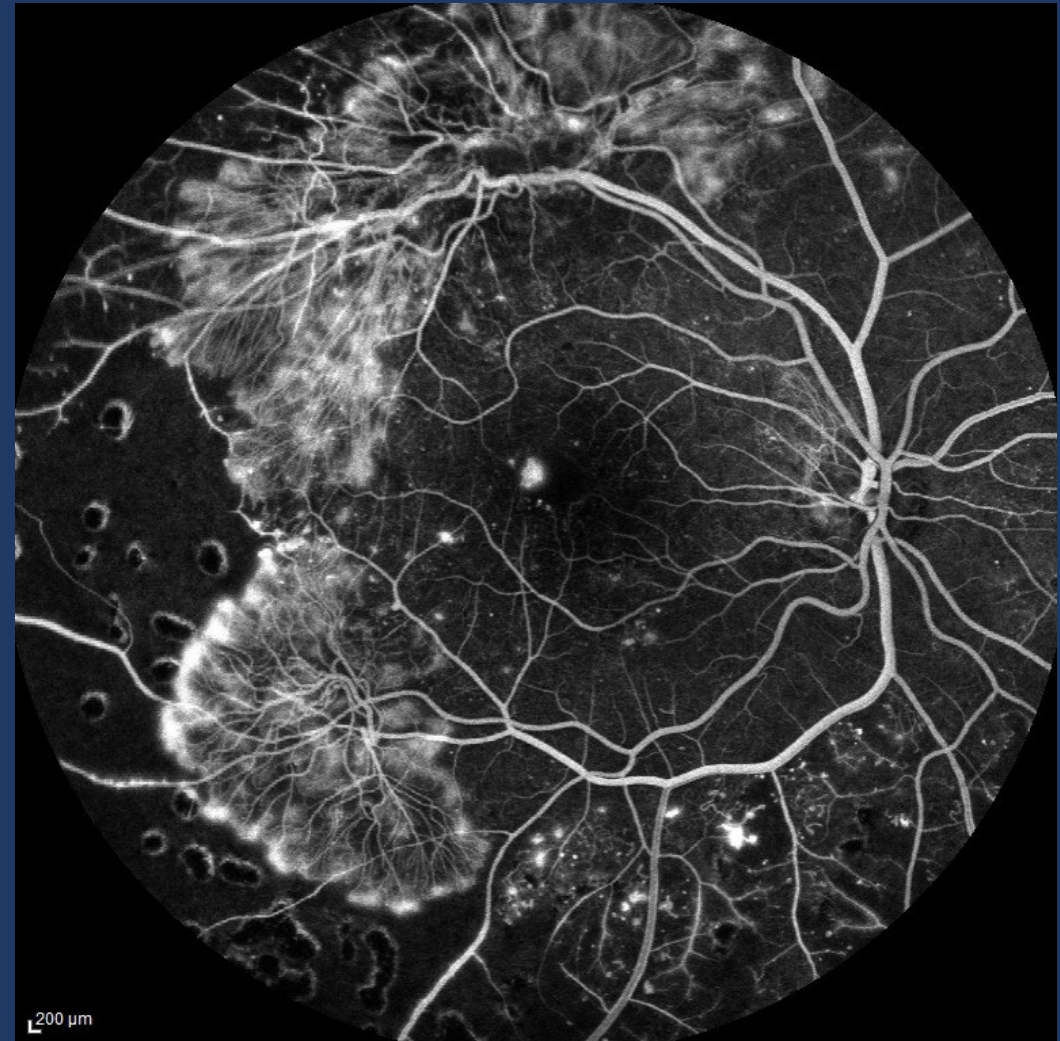

Fundus Autofluorescence

Azoor

By: Sarah Skiles
University of Iowa
Hospitals and
Clinics



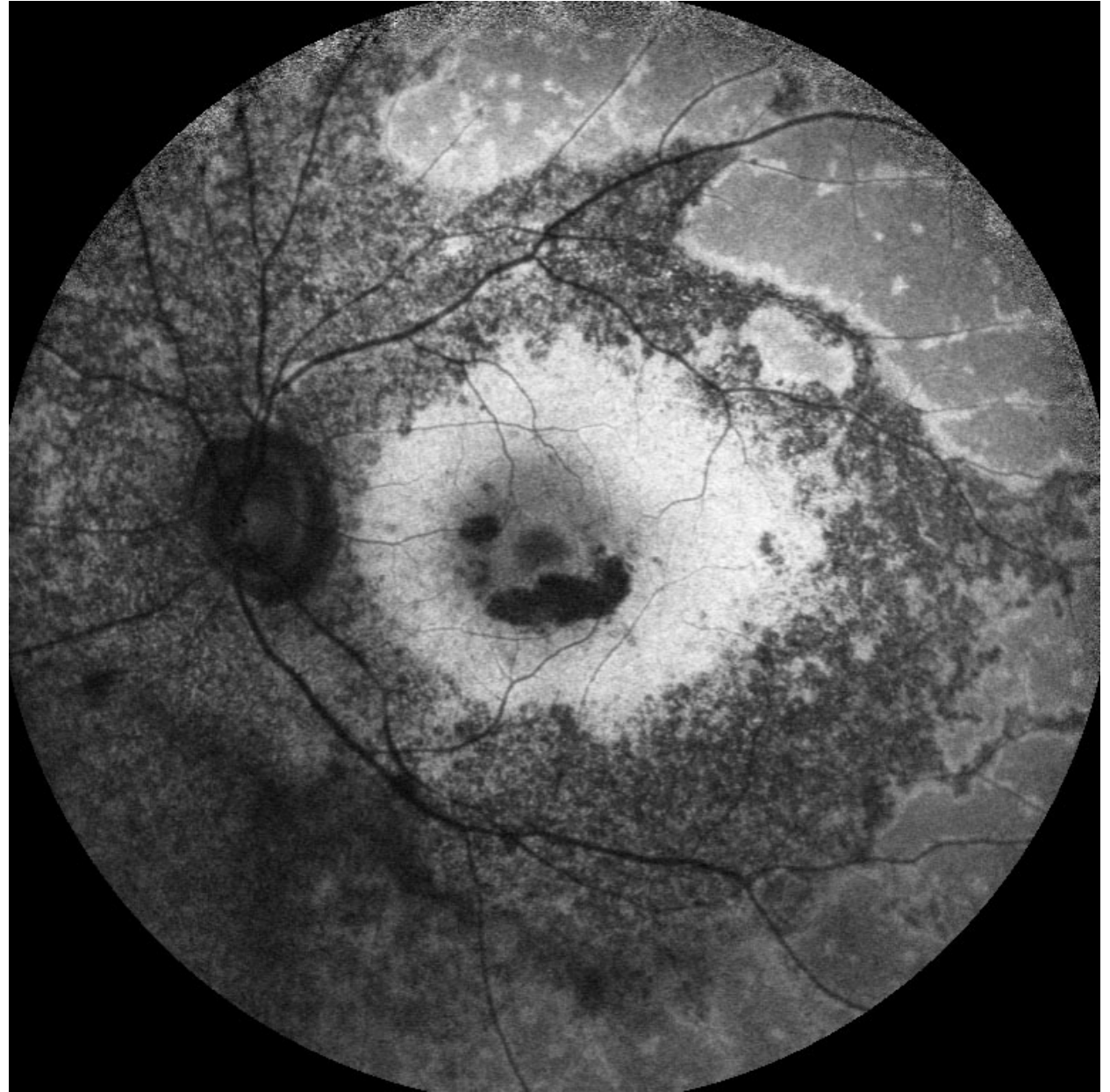

Plaquenil Toxicity

By: Darrin A.
Landry, CRA,
OCT-C
Eyecare
Medical Group



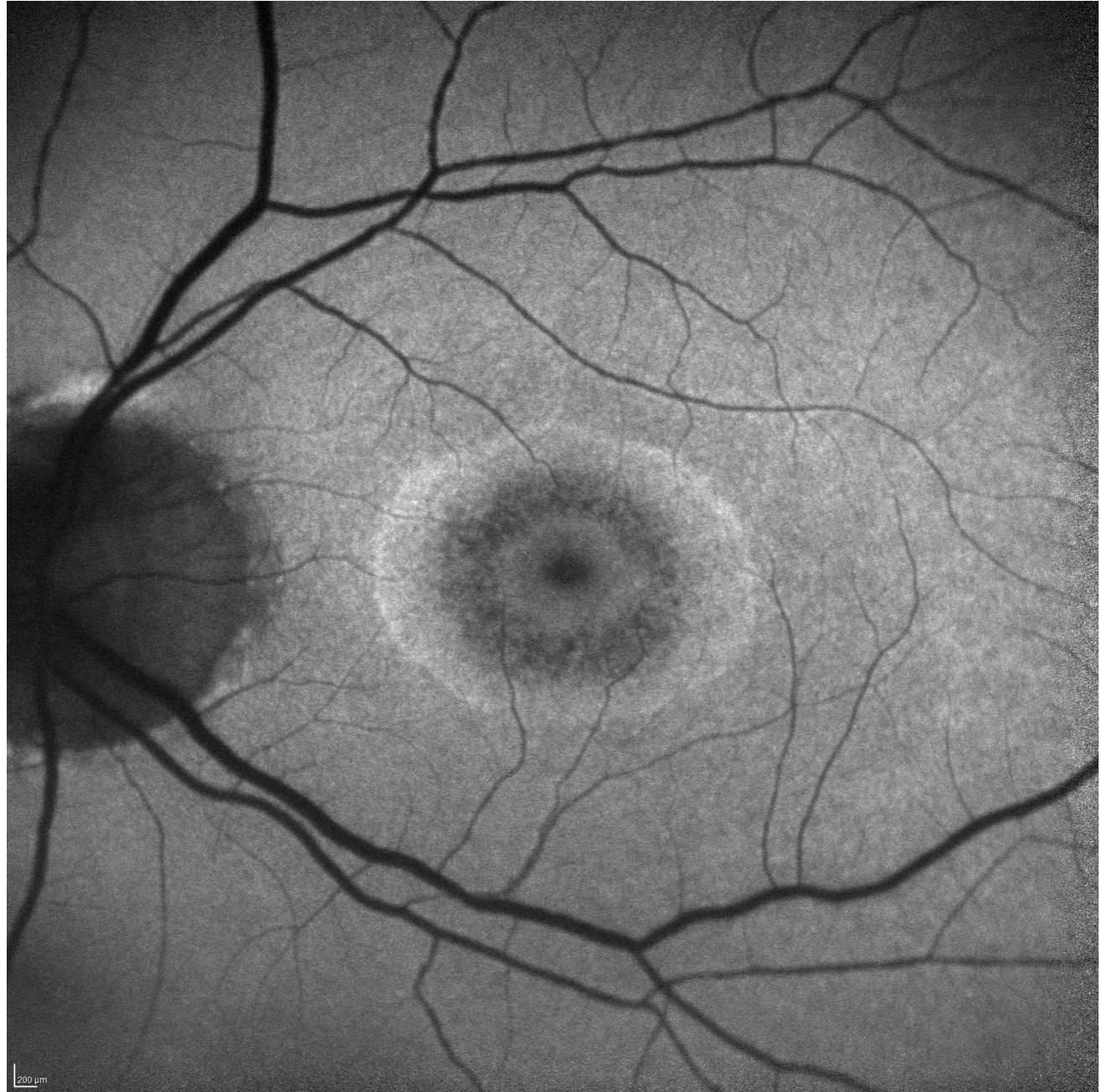

Stargardts

By: Darrin A.
Landry, CRA, OCT-C
Eyecare Medical
Group



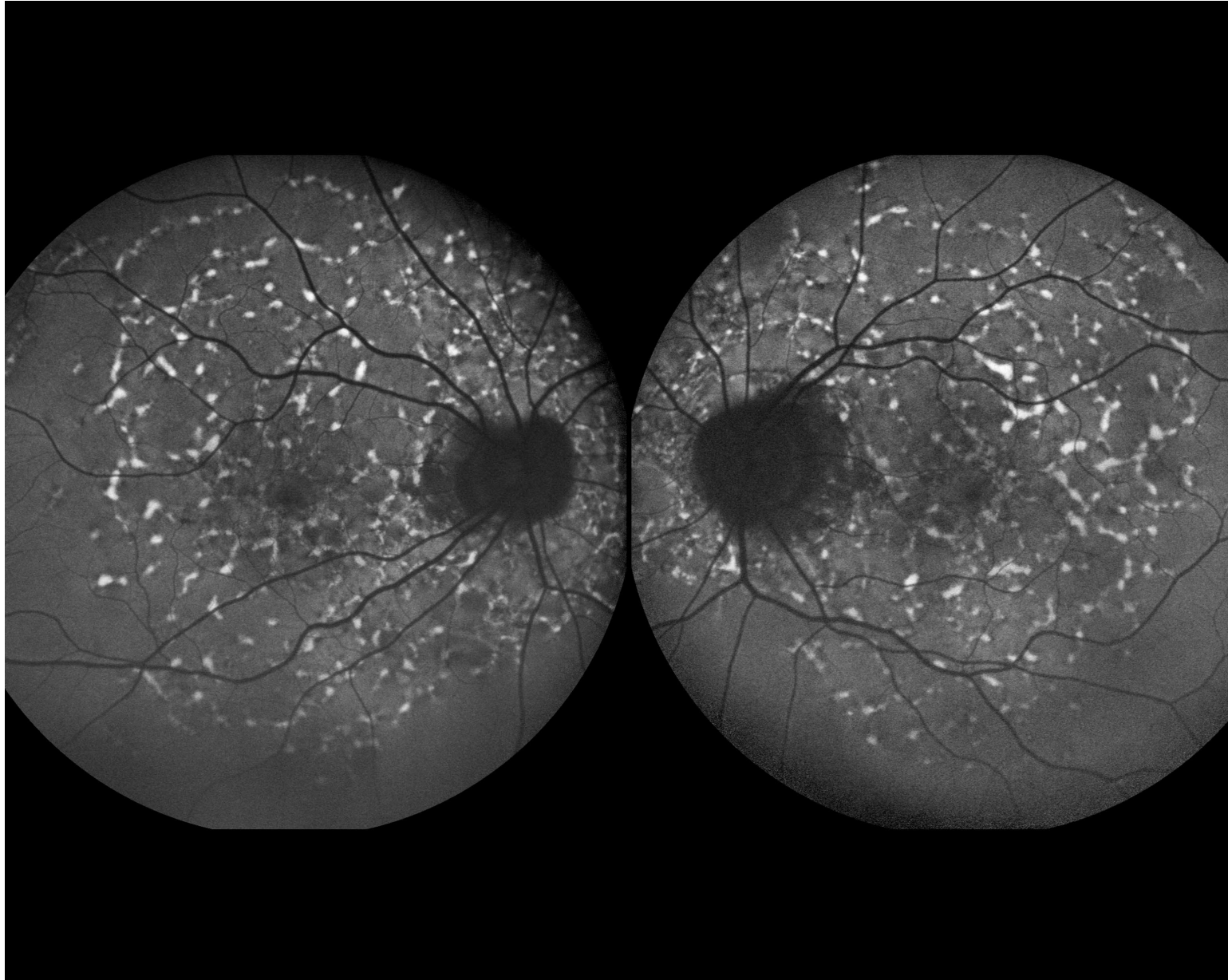

Fundus Photography, High Magnification, 20°

Acute Endophthalmitis and Crvo

Jody Troyer, CRA
University of Iowa
Hospitals and
Clinics Department
of Ophthalmology



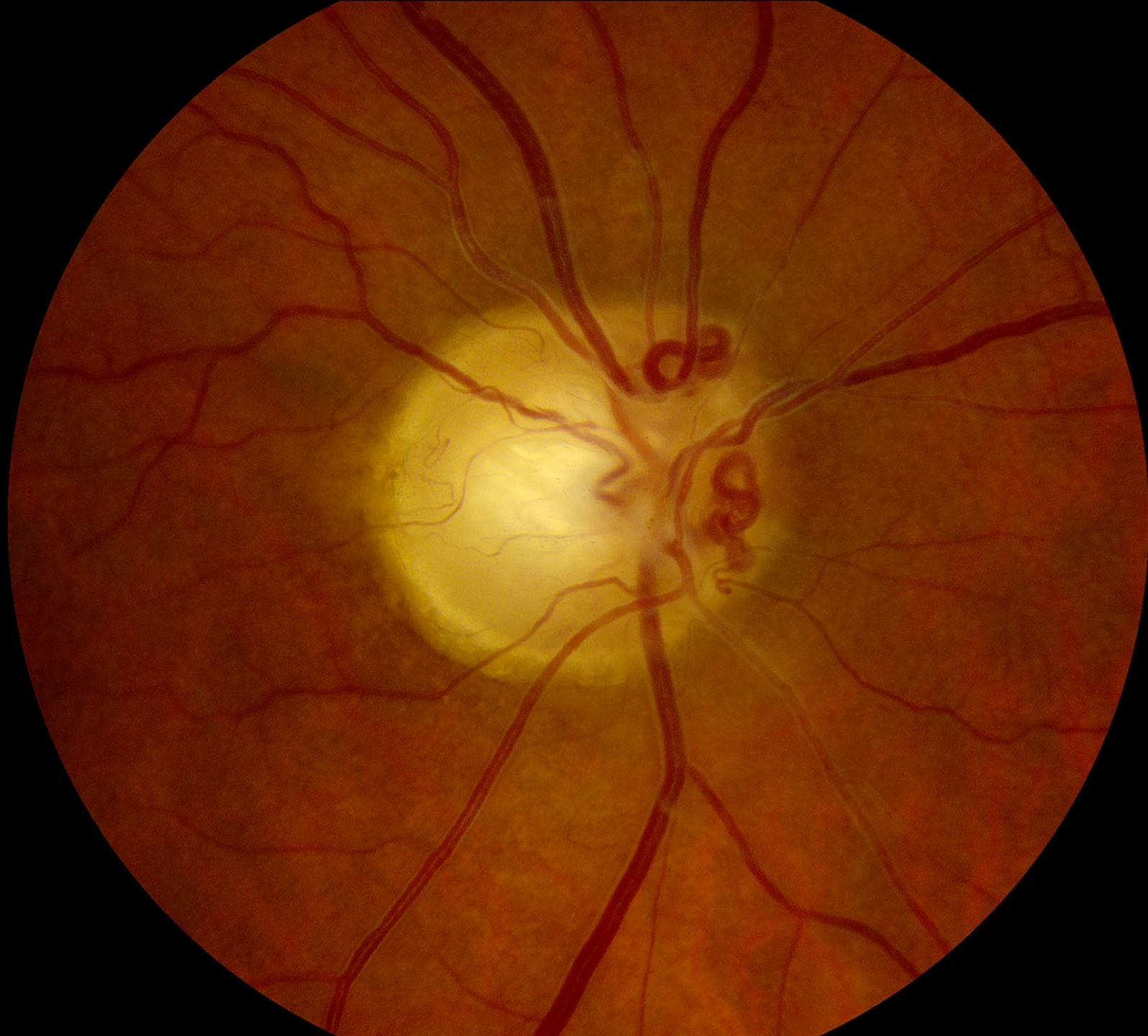

Optic Disc Edema

Sarah L. Skiles
University of Iowa
Hospitals and
Clinics



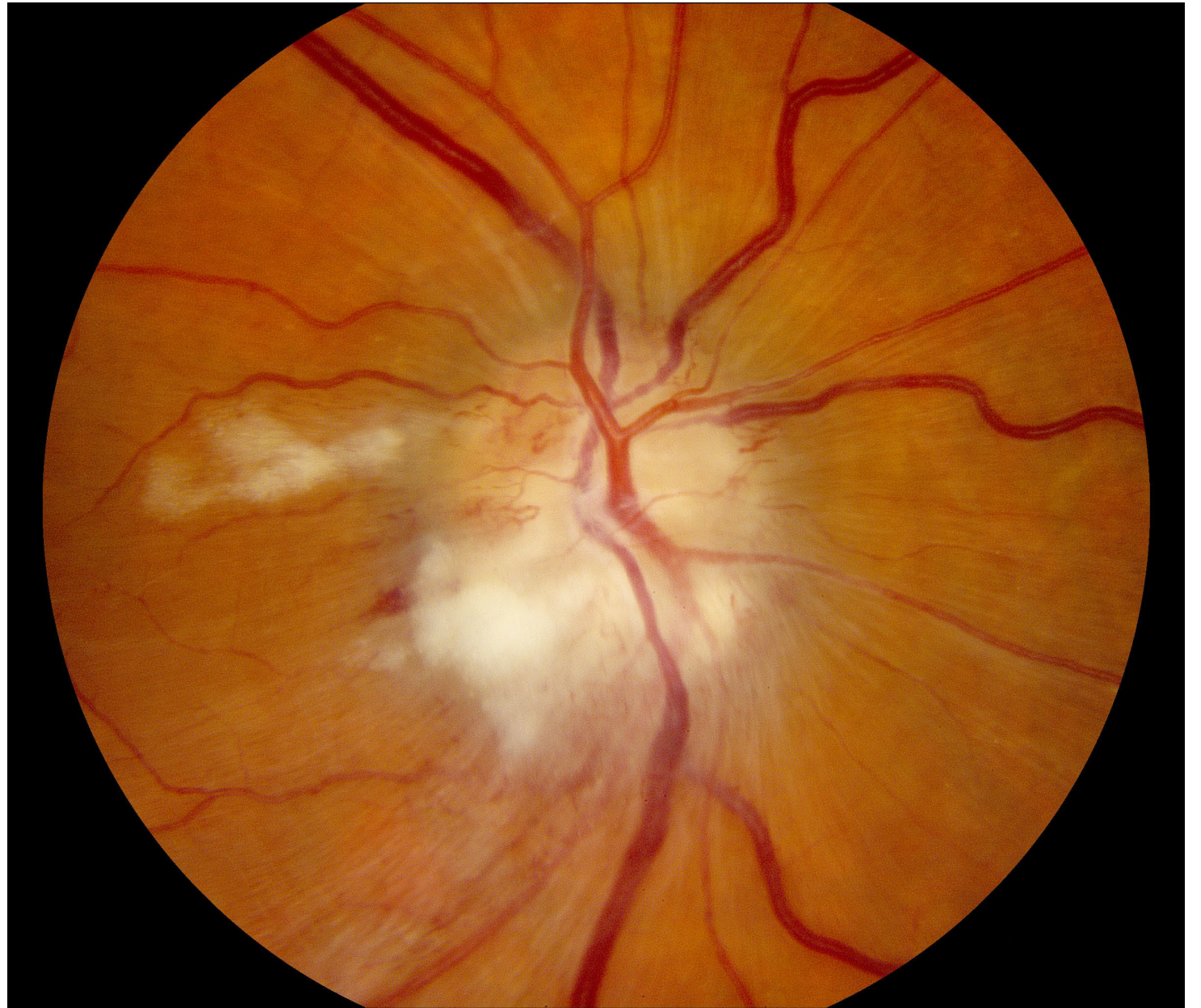

Fundus Photography,
Normal, 30°-40°



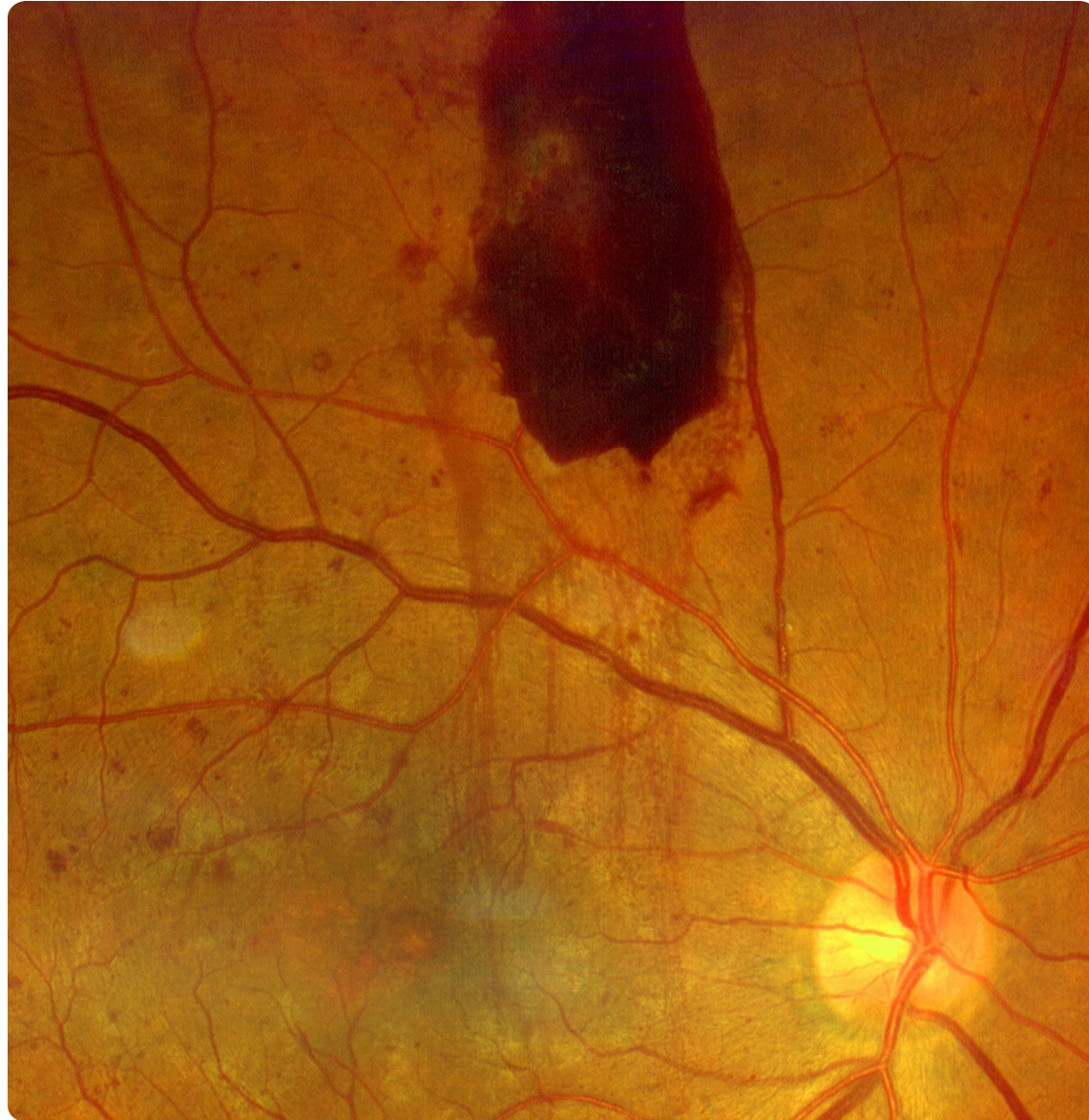

PDR Retinal Hemorrhage

By: Darrin A.
Landry, CRA, OCT-C
Eyecare Medical
Group





Resistance of the Pull - Epiretinal Membrane with Vitreo-Macular Traction

By: Prasanna
Venkatesh Ramesh
Mahathma Eye
Hospital Private
Limited



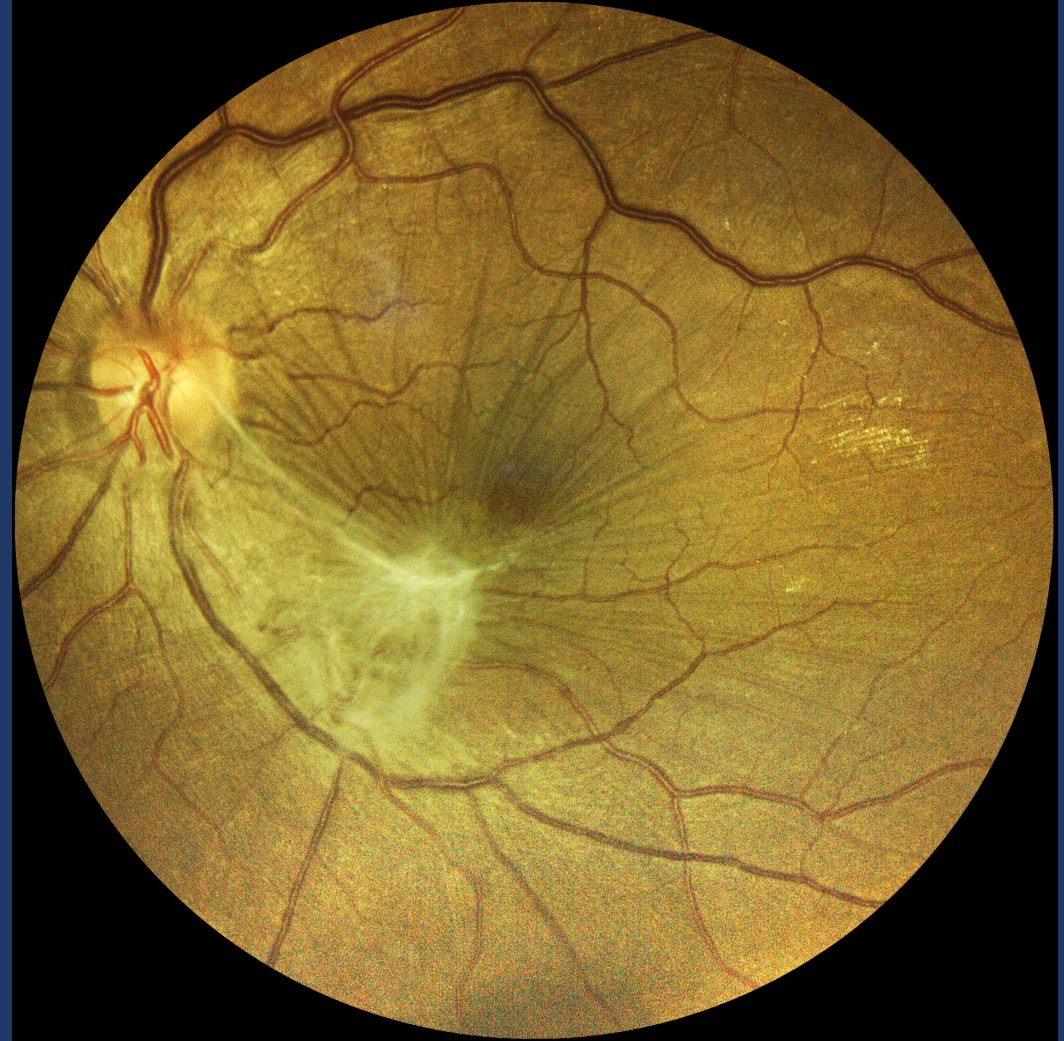

Fundus Photography,
Wide Angle, 45°+

Central Retinal Artery Occlusion

By: Jody Troyer, CRA
University of Iowa Hospitals
and Clinics Department of
Ophthalmology





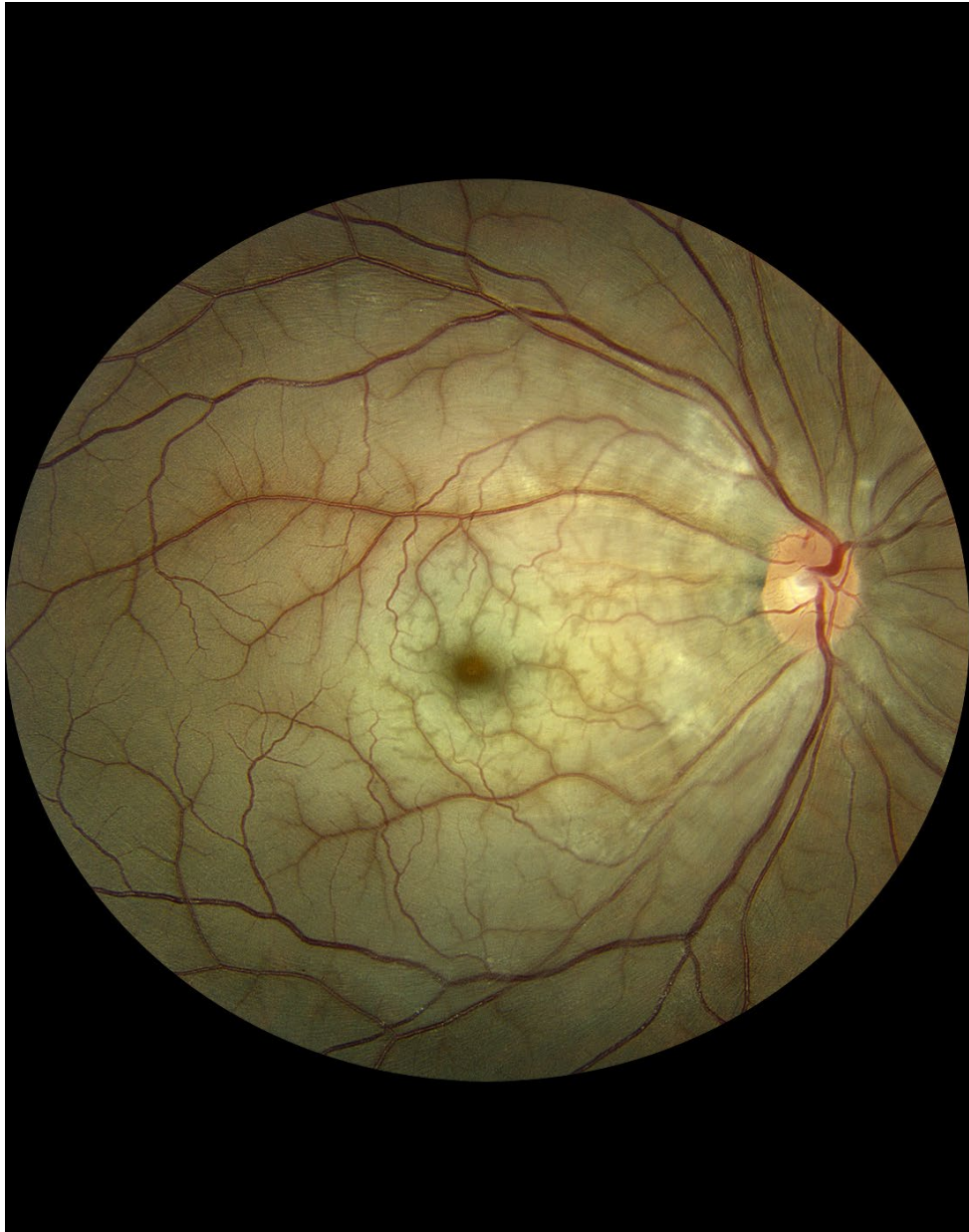

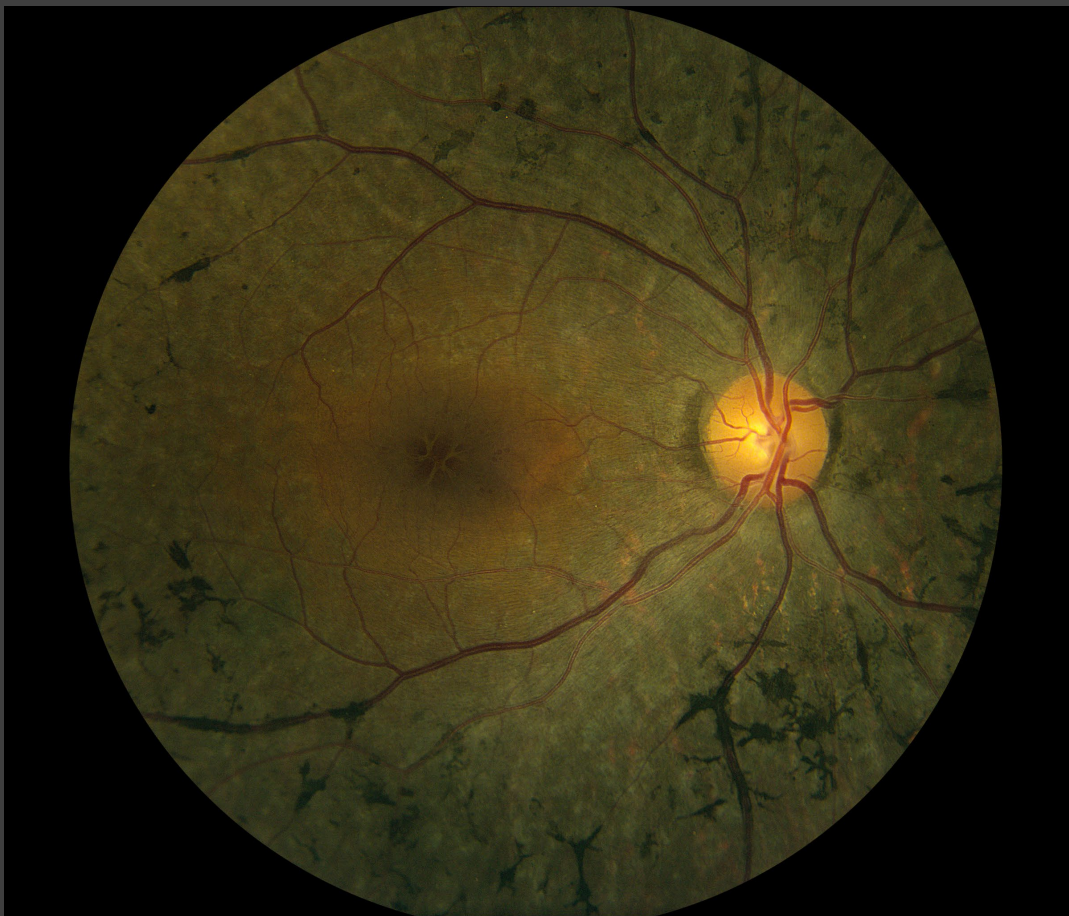

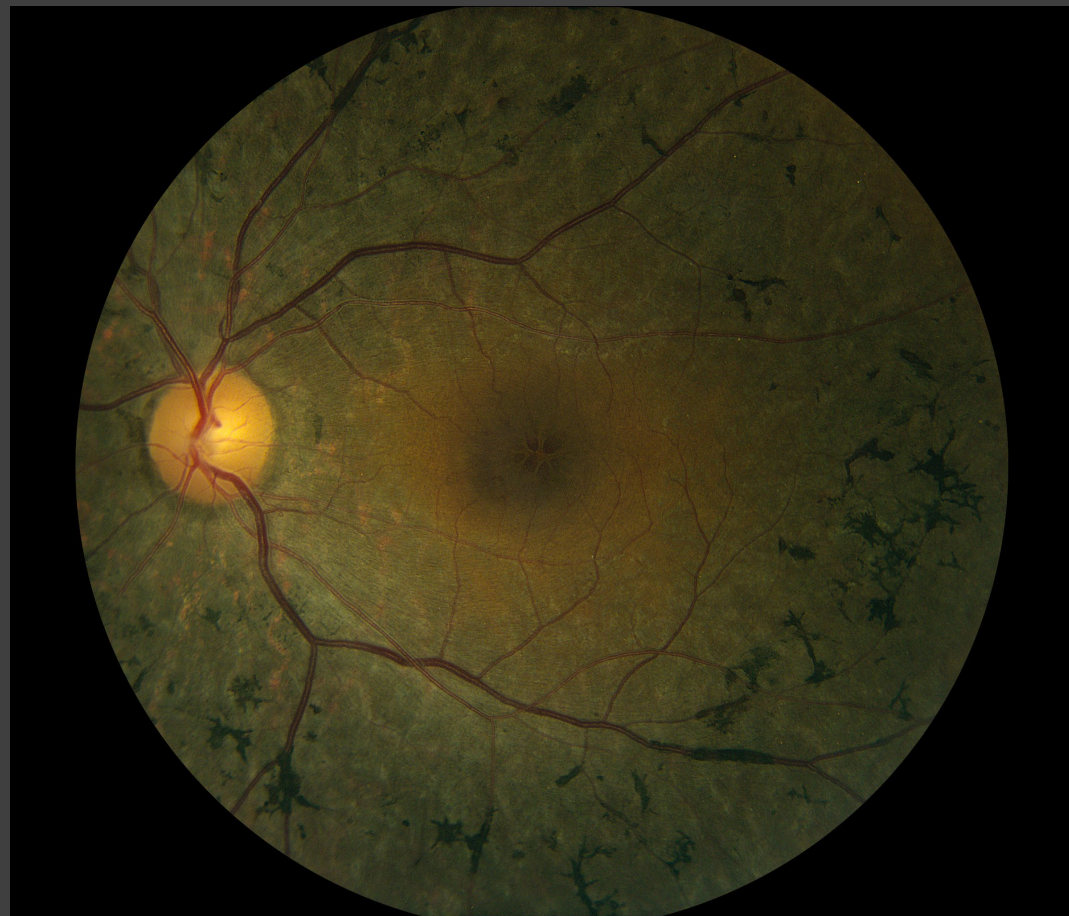

RP with CME
Tracey Troszak
Henry Ford Health System



Papilledema

By: Sarah L Skiles
University of Iowa
Hospitals and
Clinics





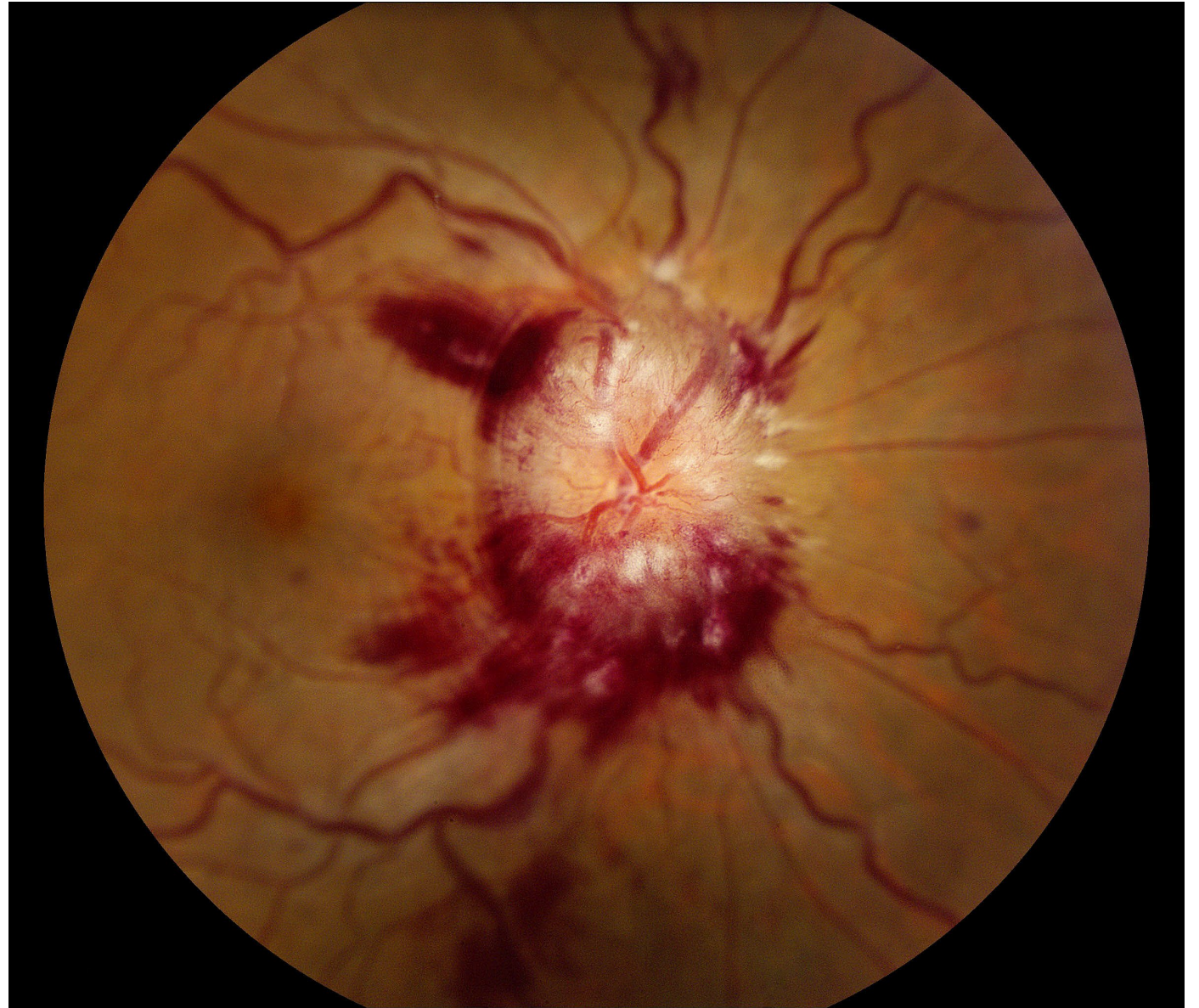

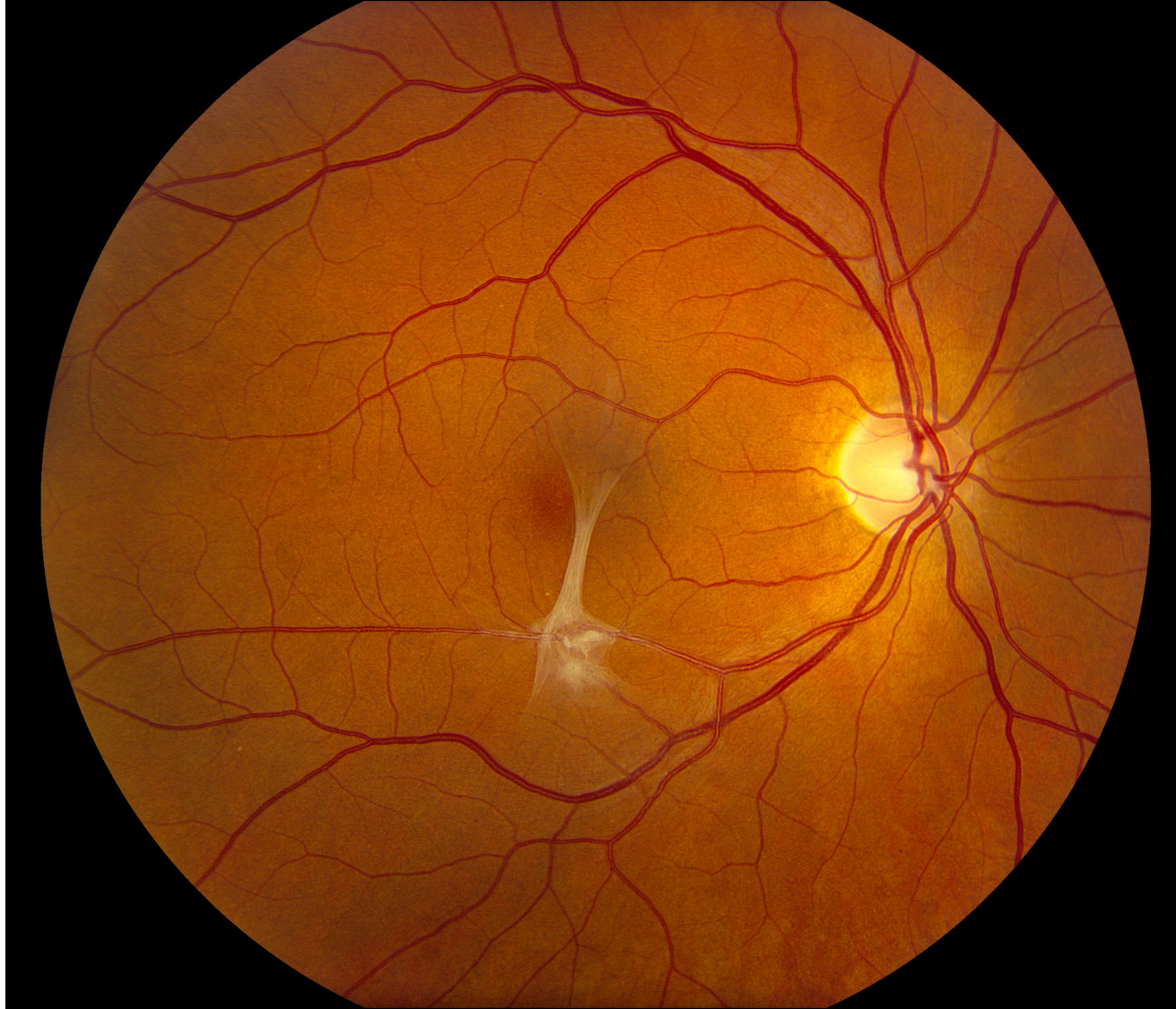

Vmt
By: Derick Ashley
Henry Ford Health
System

Gonio Photography



Surreal Roots of the Rudimentary Iris Stump - Aniridia

By: Prasanna
Venkatesh Ramesh
Mahathma Eye
Hospital Private
Limited



Kelman IOL with Iris Neovascularisation

By: Surinder
Kumar
Dr Haifa Eye
Hospital, Bahrain.



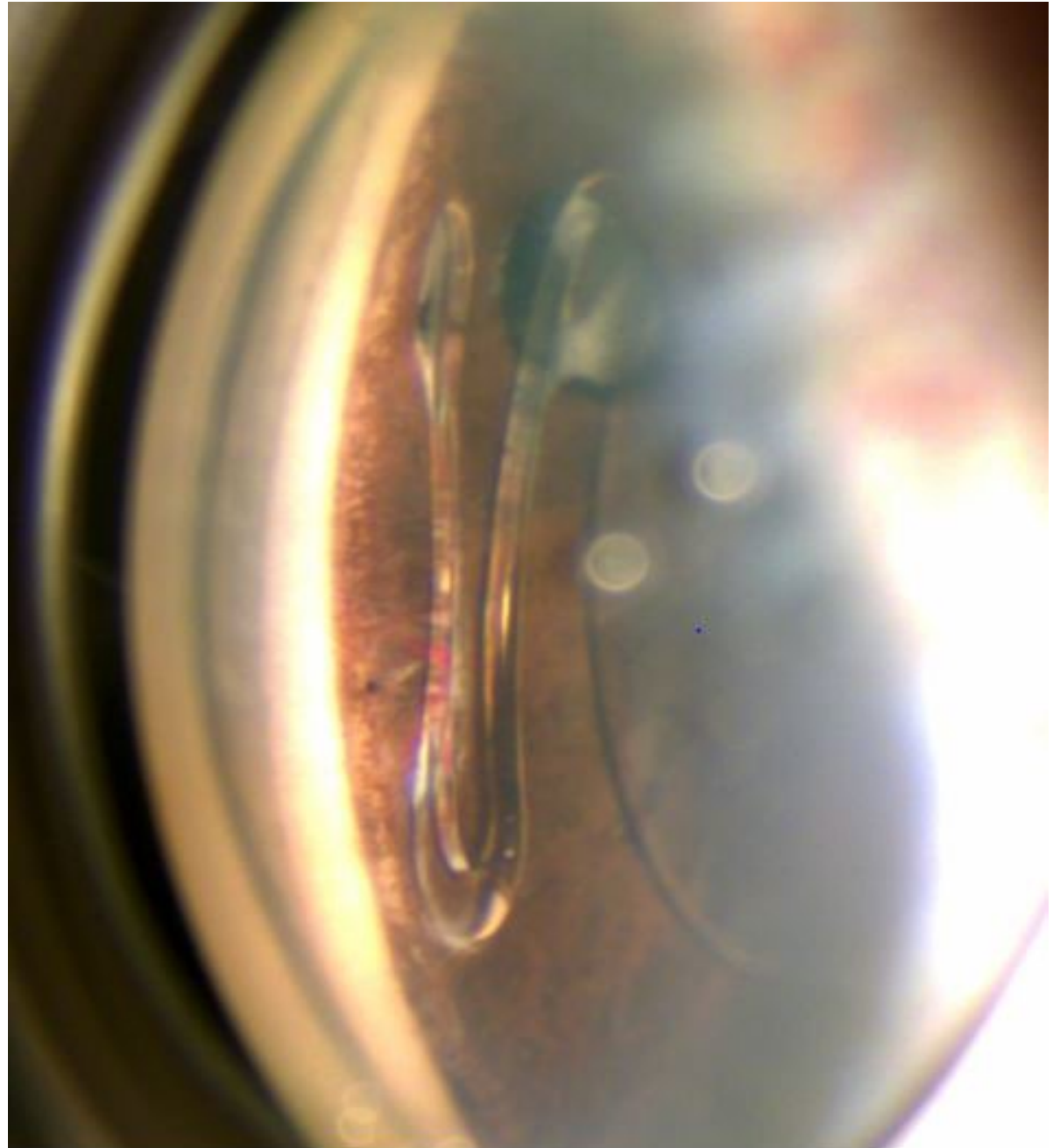

Gross Specimen Photography





Extruded IOL

By: Denice
Barsness
California Pacific
Medical Center
Dept. of
Ophthalmology



ICG Angiogram

Feeder Vessel

By: Darrin A. Landry,
CRA, OCT-C
Eyecare Medical Group



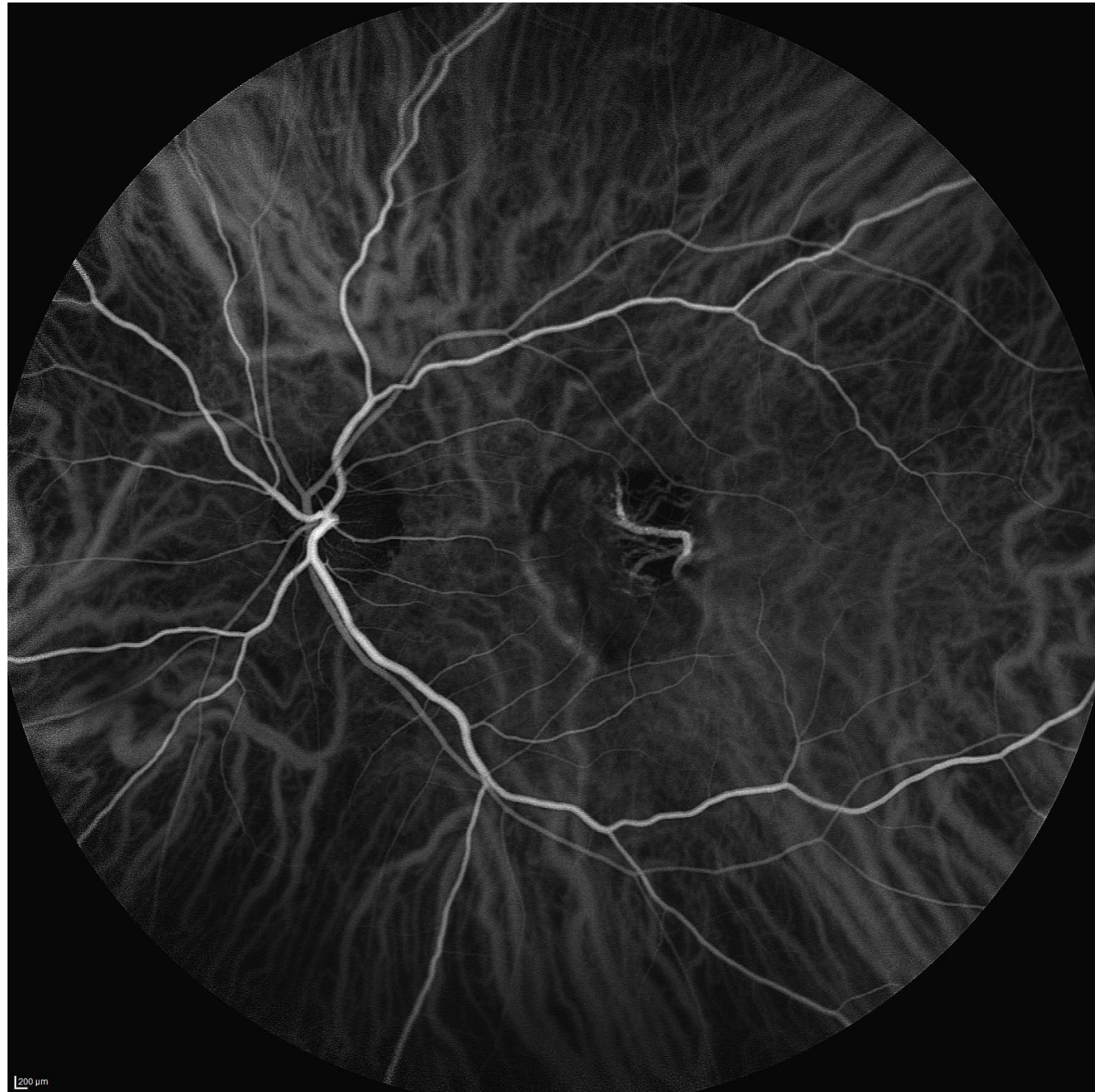

Gleaming in the Gloom - Vogt-Koyanagi-Harada Disease

By: Prasanna
Venkatesh Ramesh
Mahathma Eye
Hospital Private
Limited



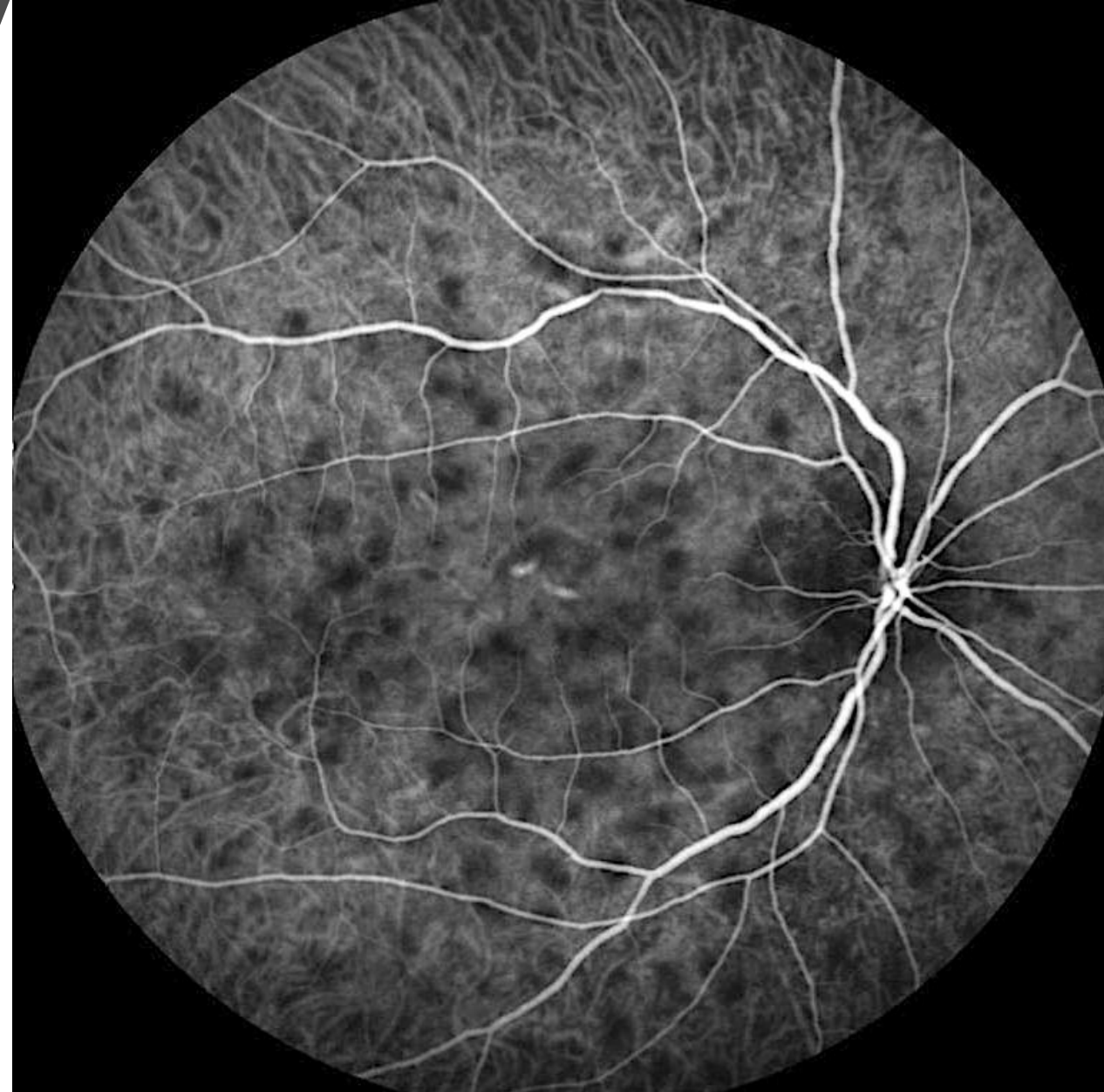

Instrumentation Photography







The 3D Holographic Metaverse with HoloLens 2 - Future of Ophthalmic Counseling

By: Prasanna Venkatesh
Ramesh
Mahathma Eye
Hospital Private
Limited



Monochromatic Photography



Vascular Beading

By: Matt Raeber
Spokane Eye
Clinic





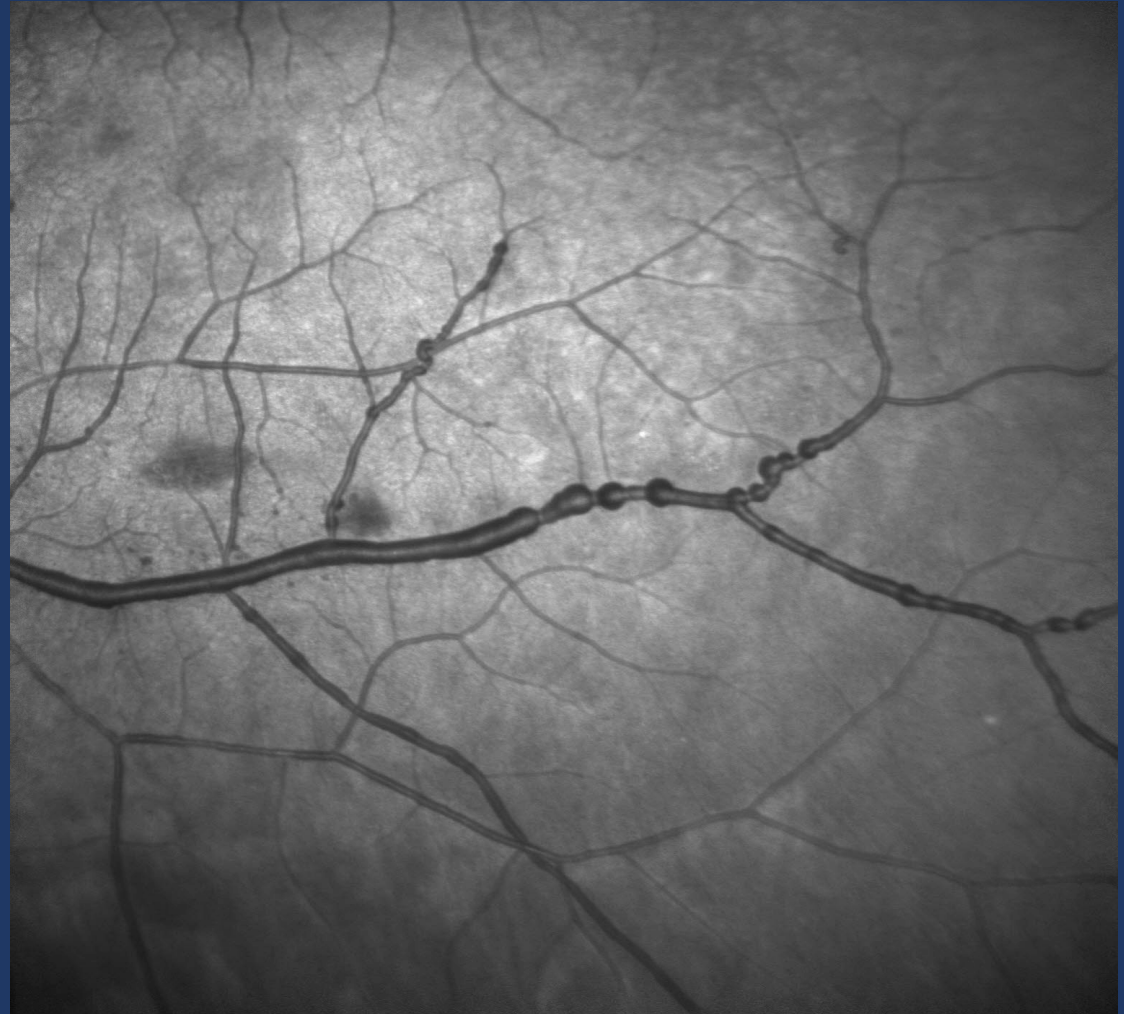

Brao Redfree

By: Nicole
Mantel
Inselspital,
Bern

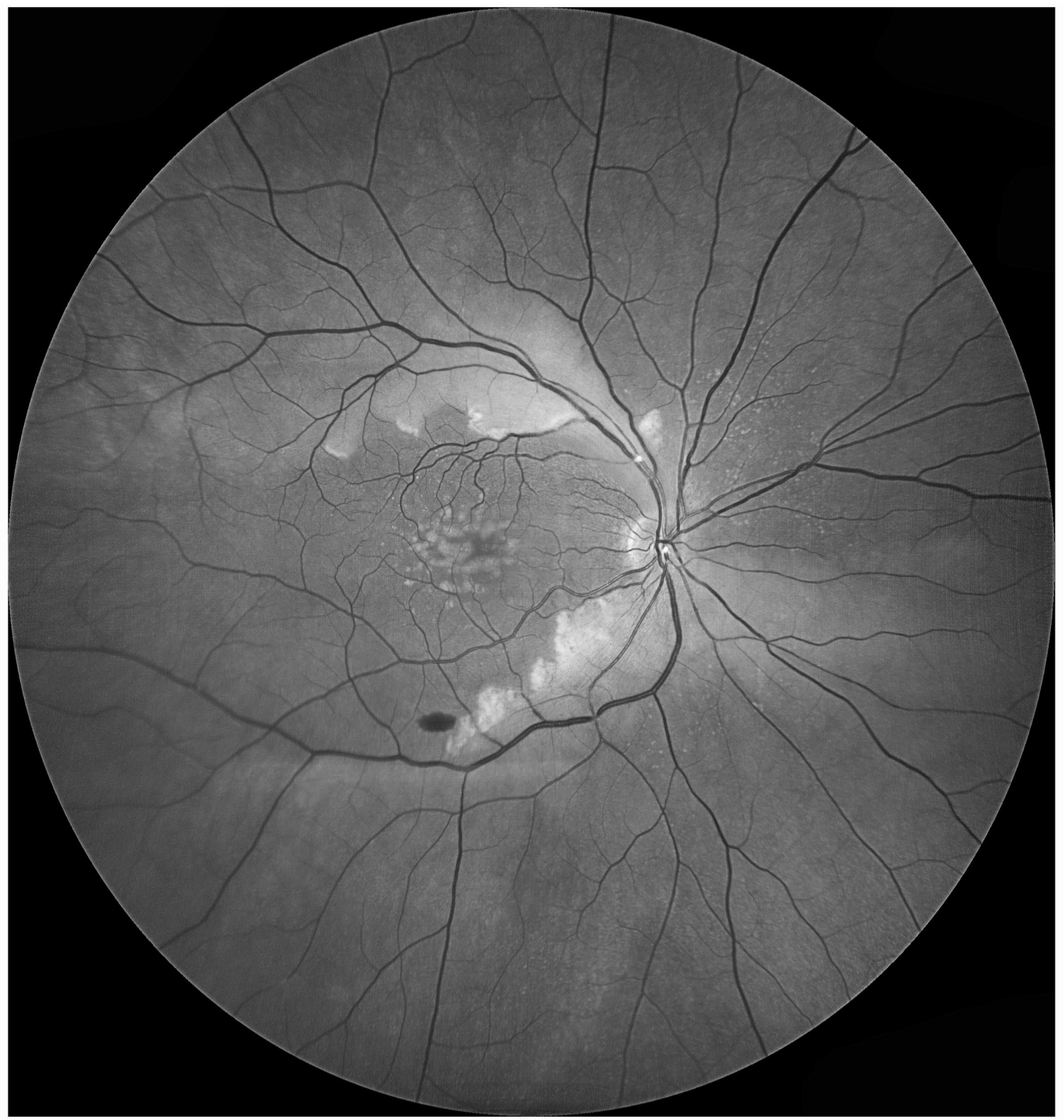

Mewds

**By: Lina K Olsauskas
Illinois Retina Associates**



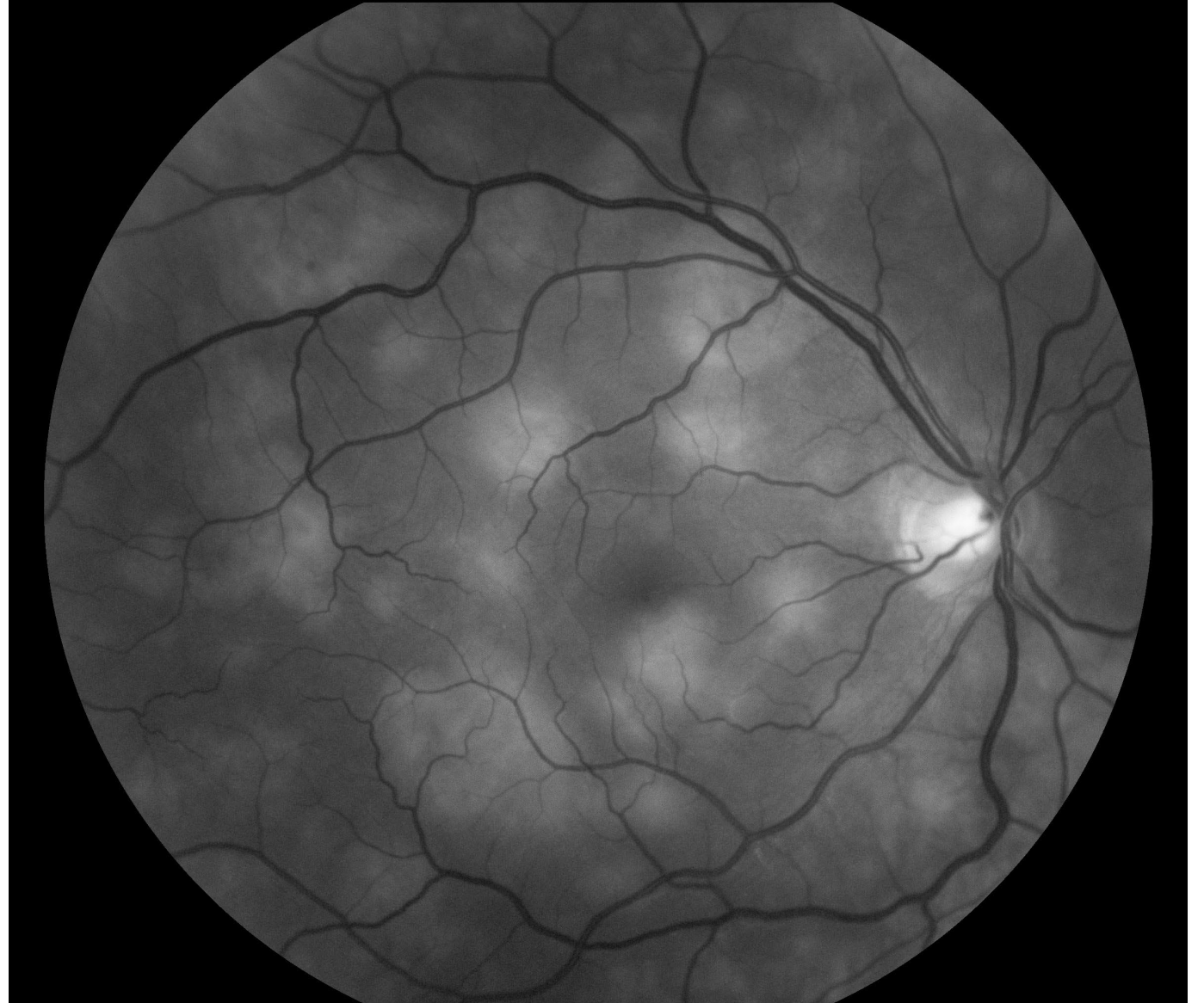

Optical Coherence Tomography



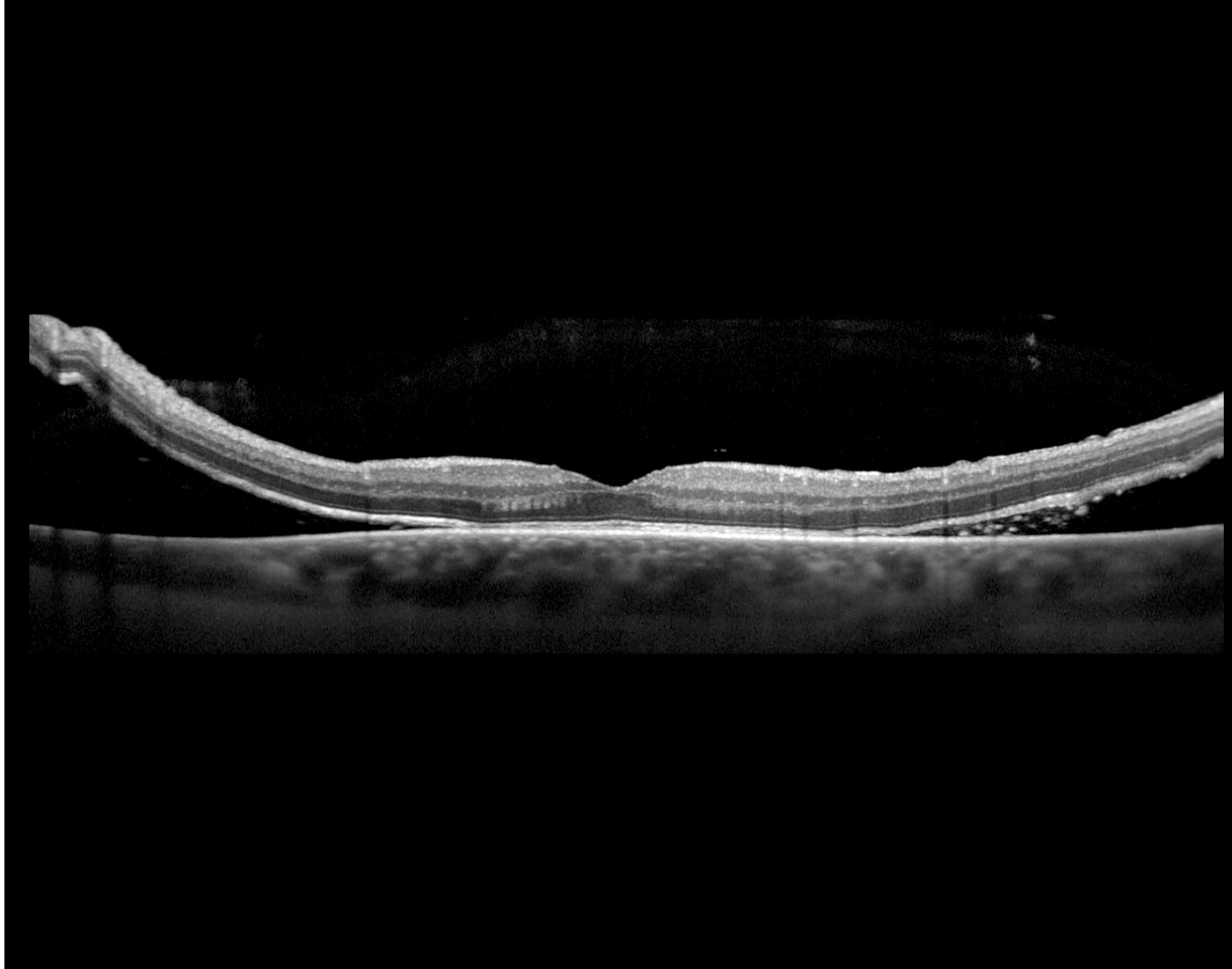

Mac-on Retinal Detachment from Multiple Directions

By: Jody Troyer, CRA
University of Iowa Hospitals
and Clinics Department of
Ophthalmology



Retinoschisis

By: Bradley Stern
Henry Ford
Health System



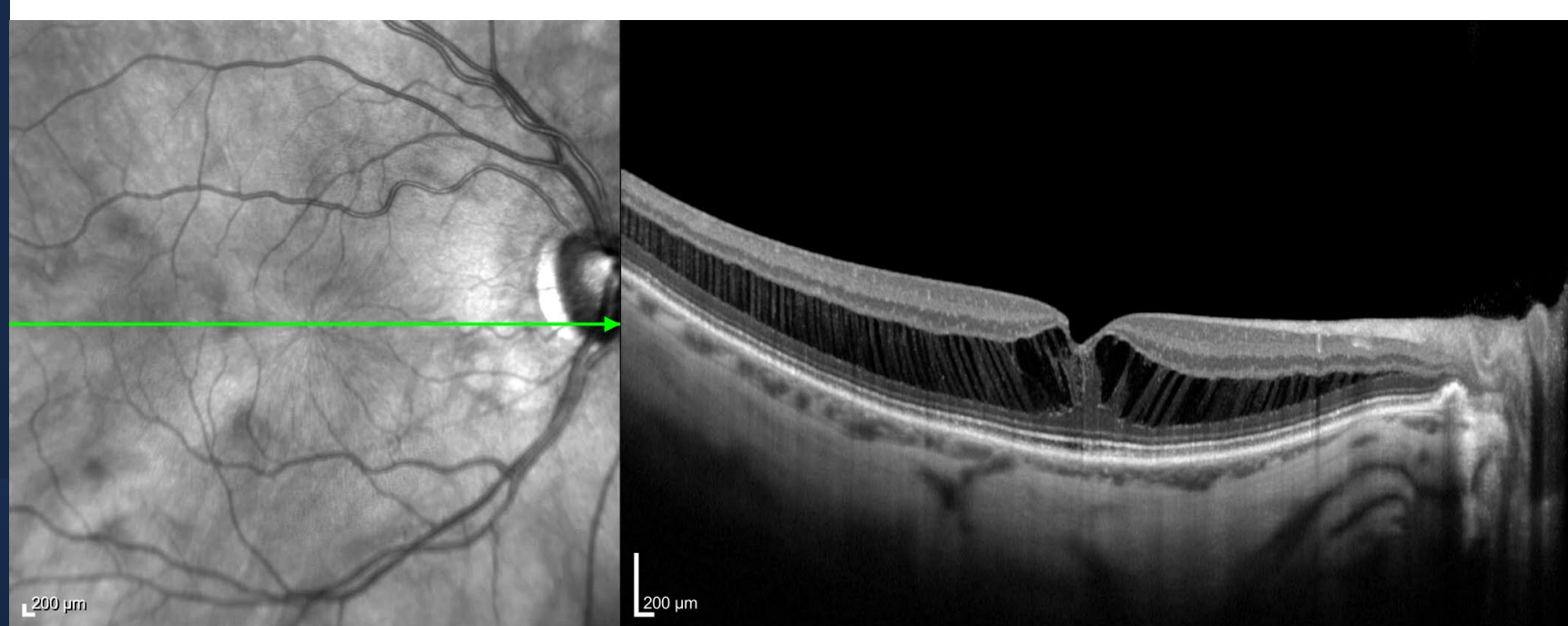

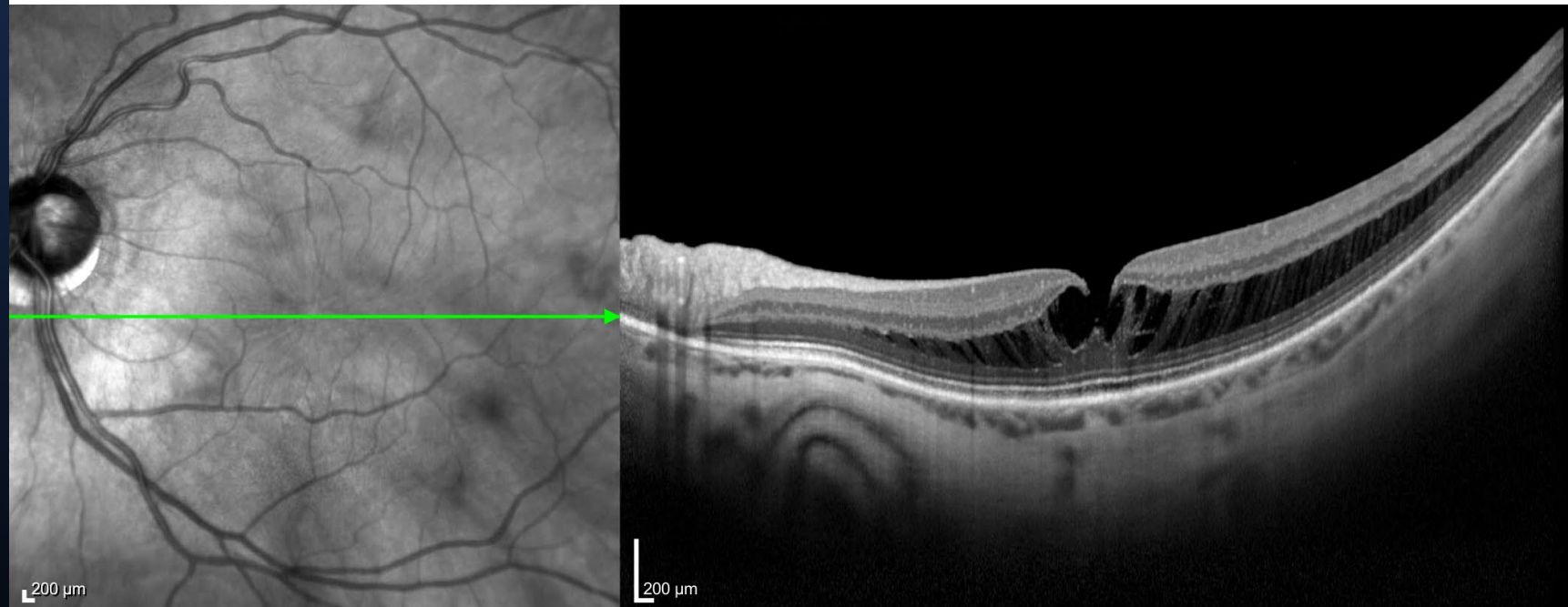

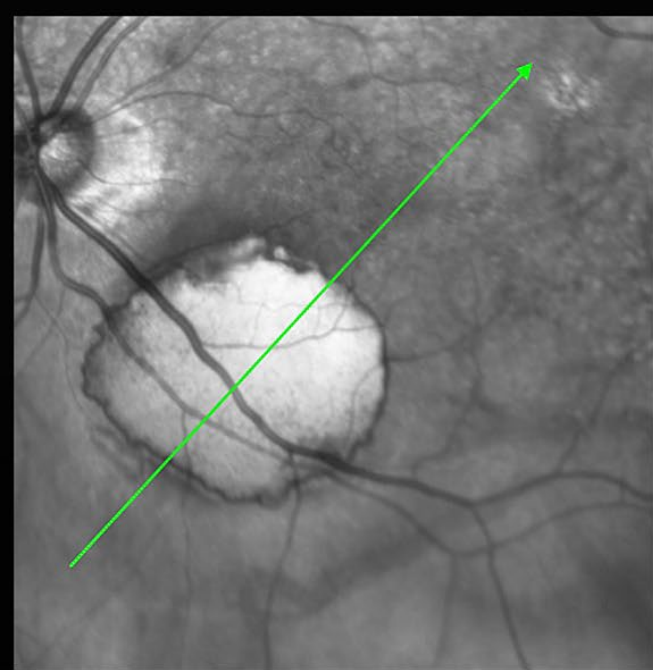

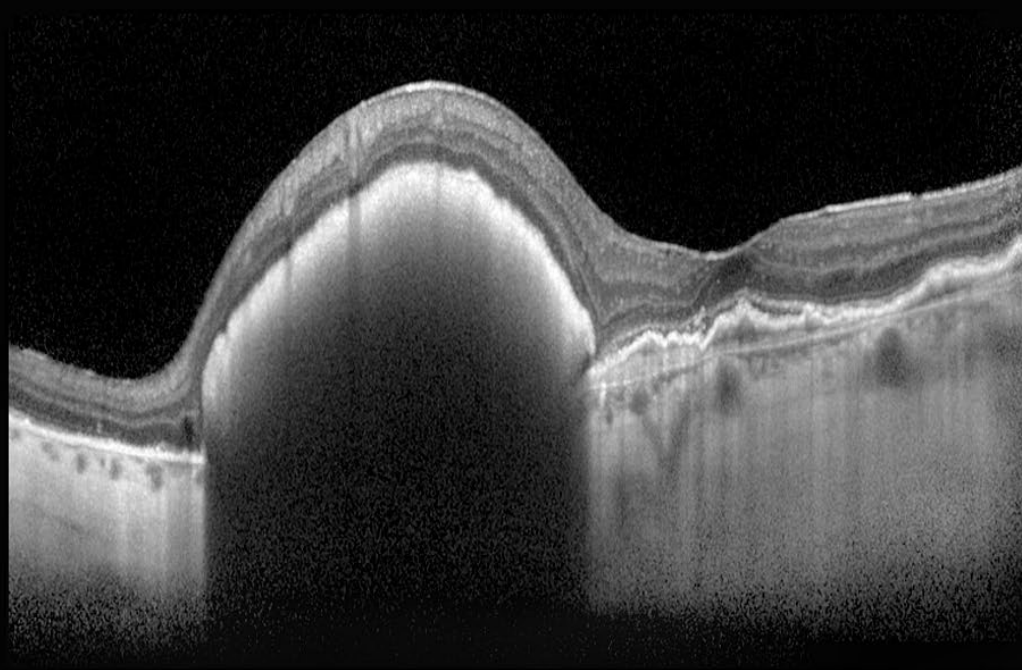

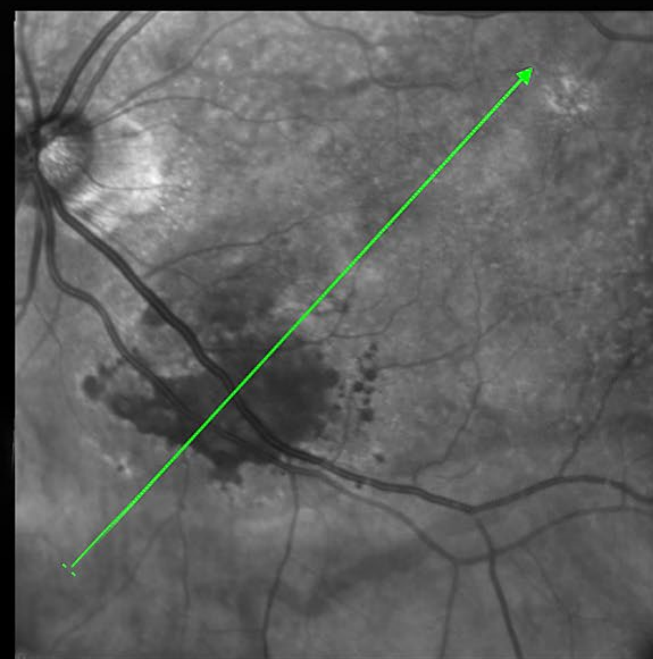

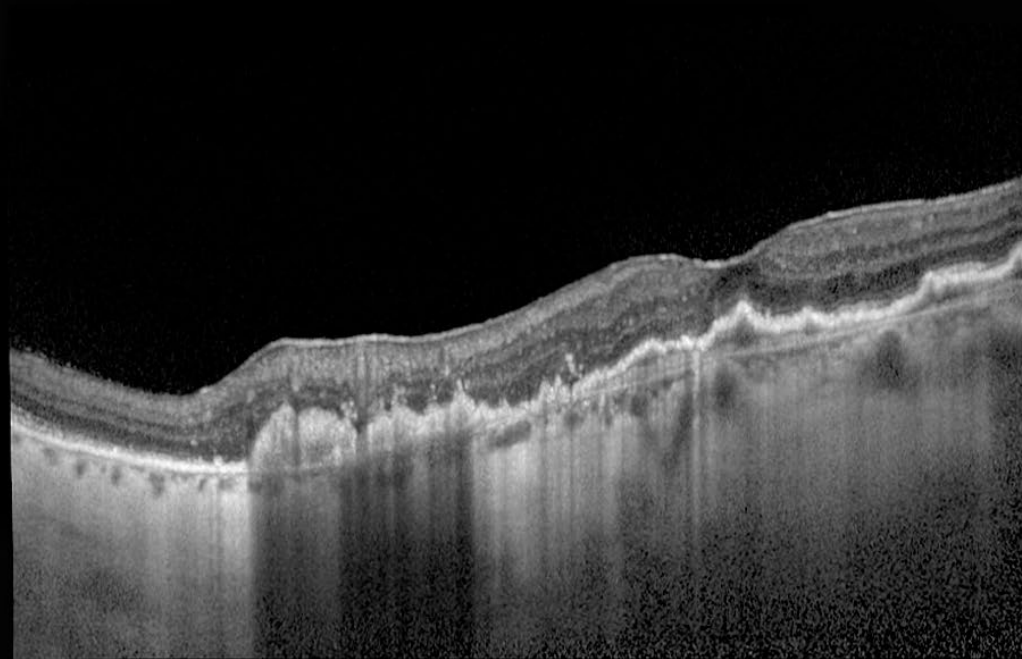

Subretinal
Hemorrhage
Resolution
By: Sean Grout,
OCT-C
UNC Hospital



Lamellar Hole

By: Anahli Jazhmin Vazquez-Galvan
Kresge Eye Institute



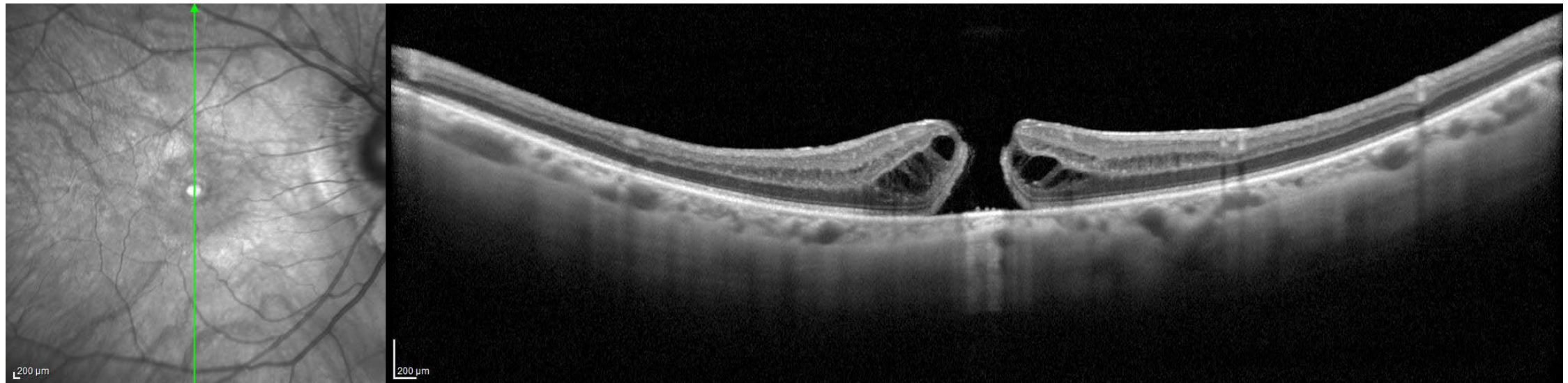

Optical Coherence Tomography Angiography

Proliferative Diabetic Retinopathy

By: Kasi Sandhanam
Singapore National
Eye Center



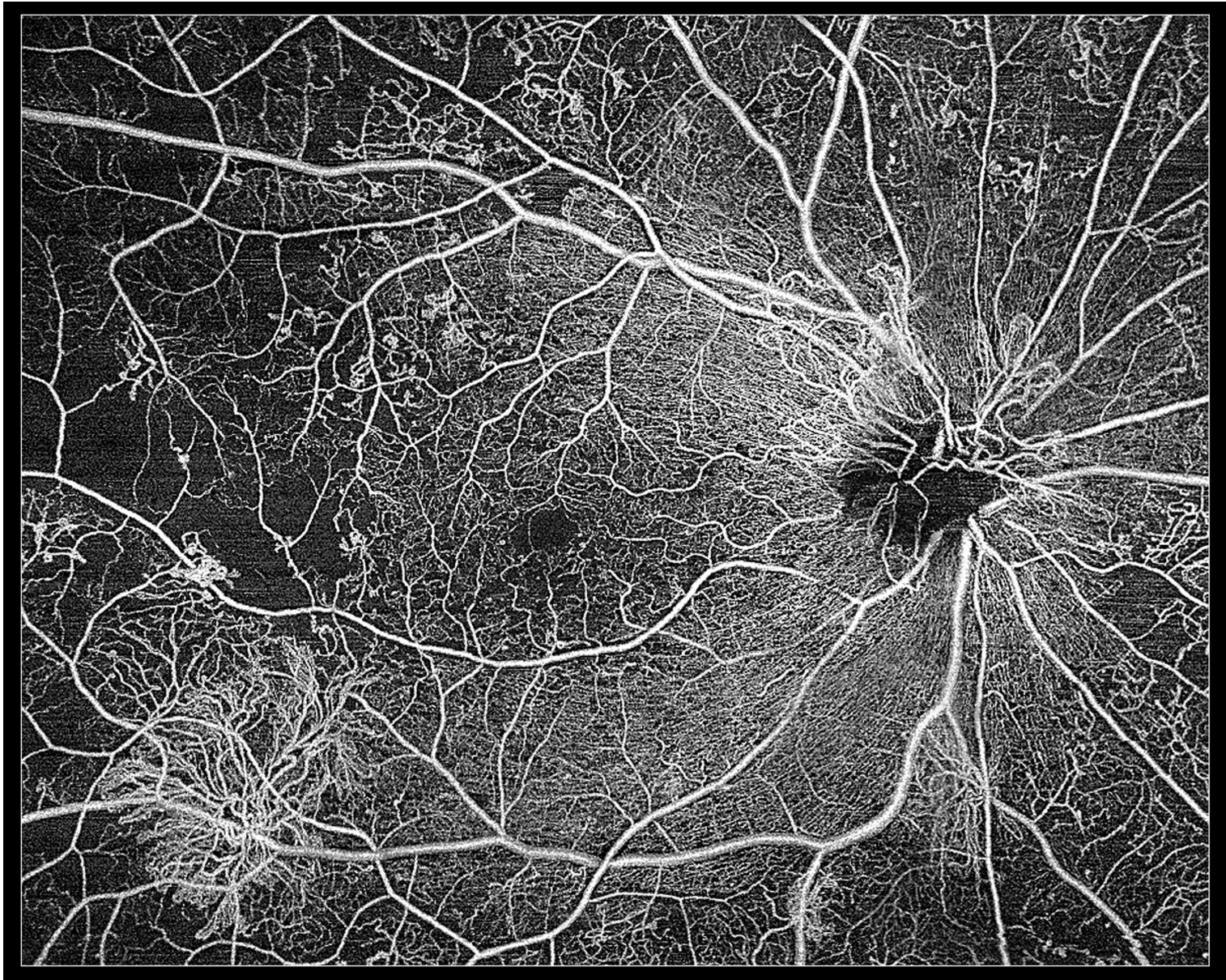

Ischemic Central Retinal Vein Occlusion

By: Kasi Sandhanam
Singapore National Eye Center



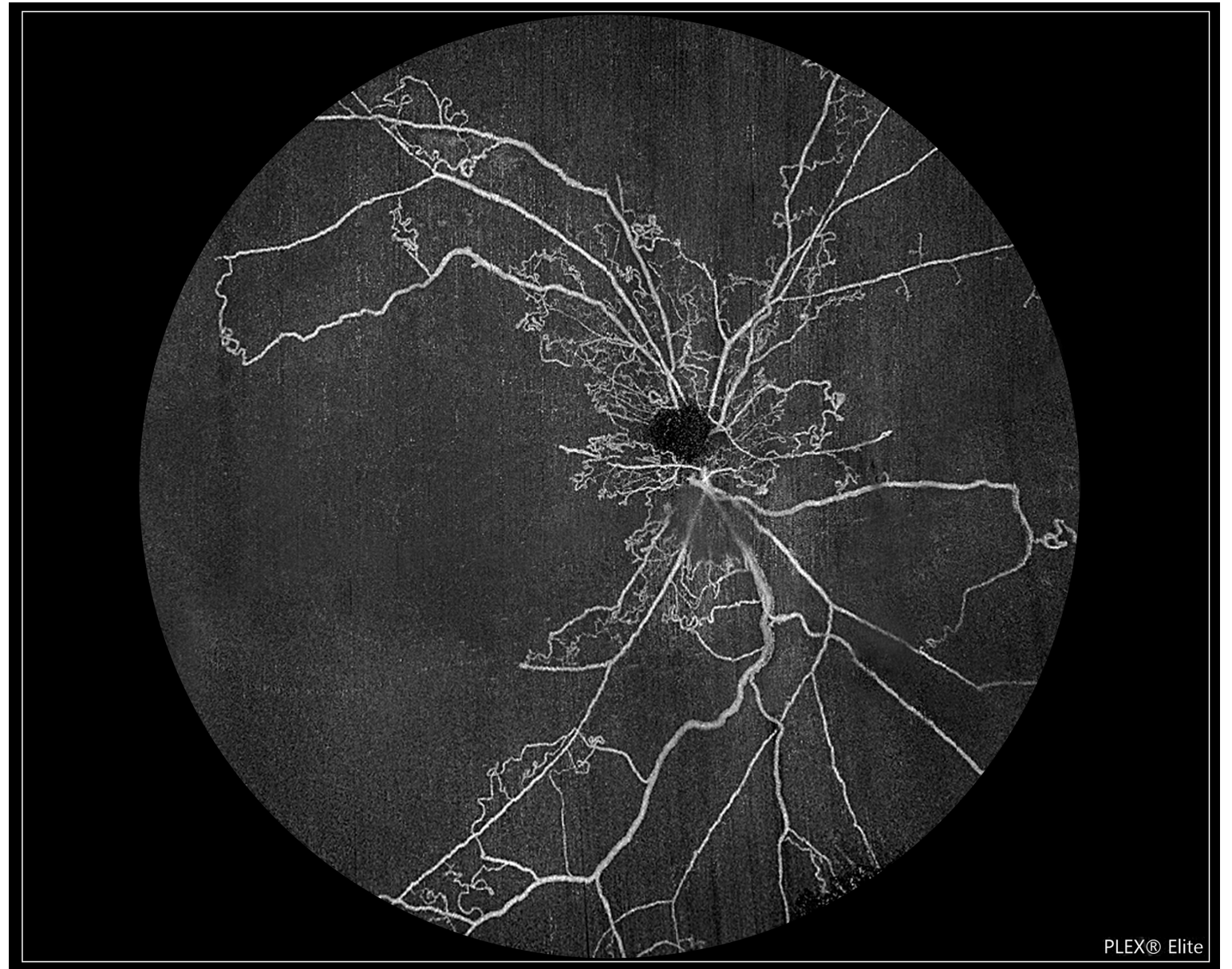

PLEX® Elite



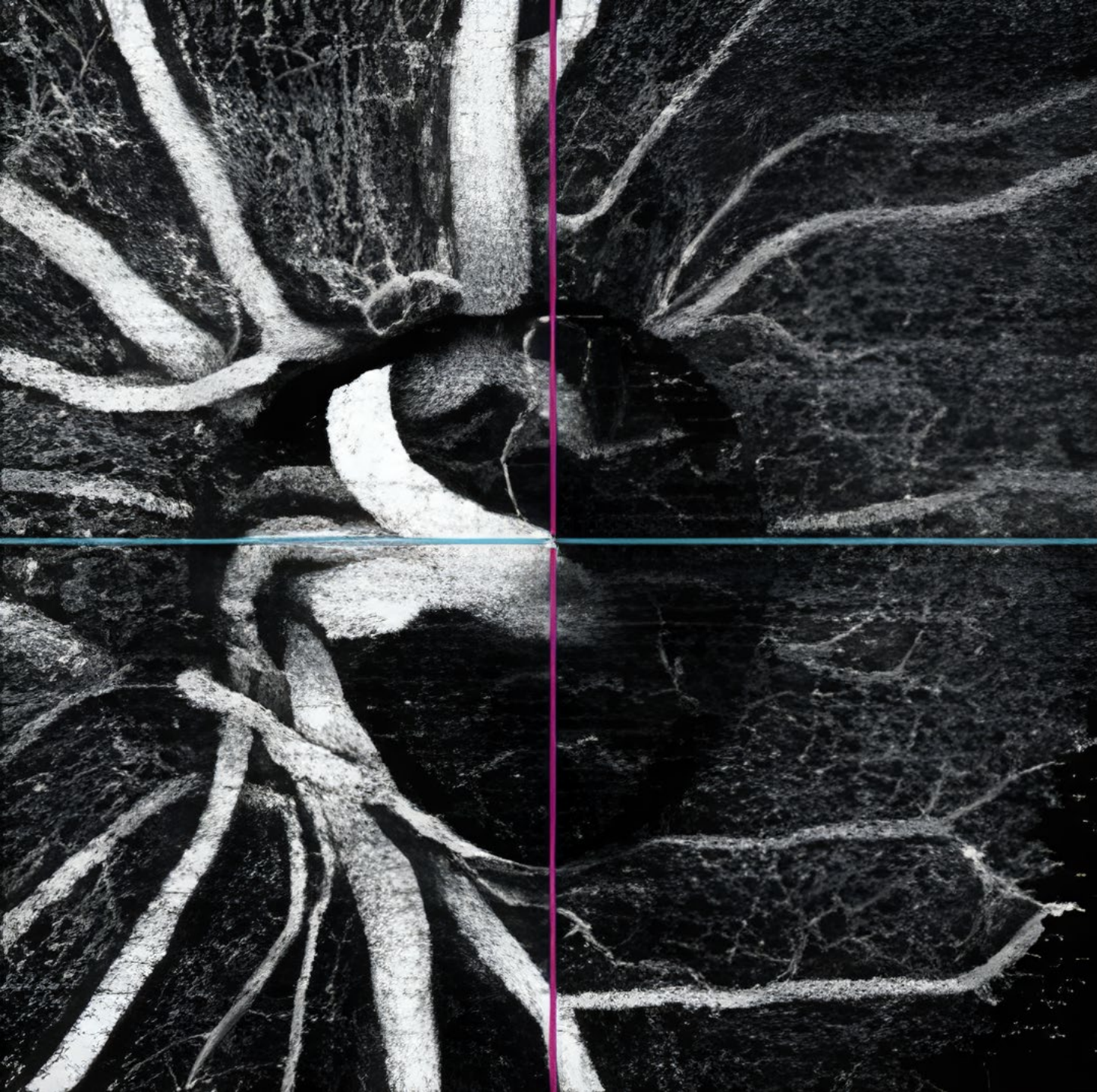

Y in the Well - Glaucomatous Optic Atrophy

By: Shruthy Vaishali
Ramesh

Mahathma Eye Hospital
Private Limited



Photo/Electron Micrography



Oestrus Ovis - Hook and Eye Closure

By: Prasanna Venkatesh
Ramesh
Mahathma Eye Hospital
Private Limited



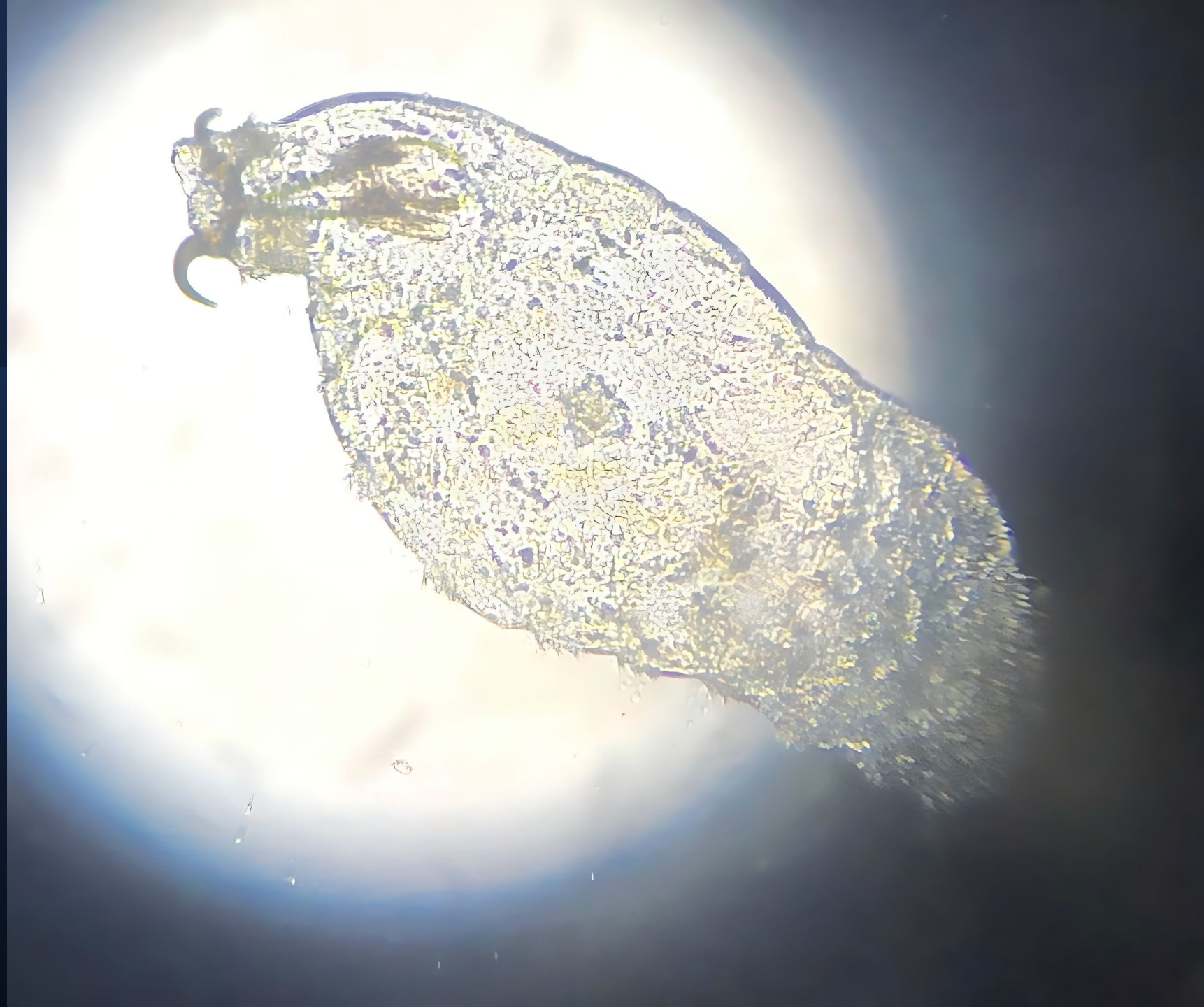

Slitlamp Photography





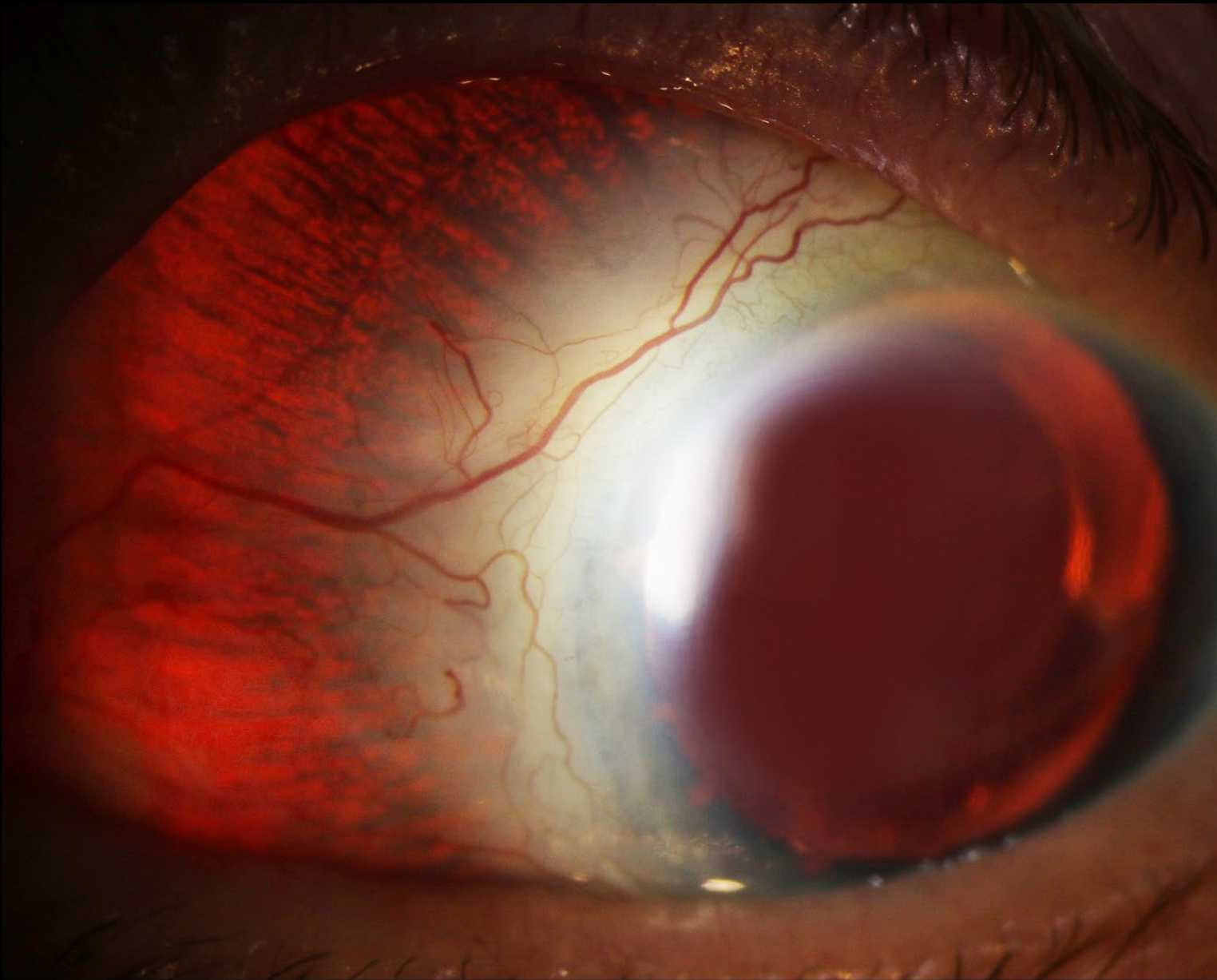

Necrotizing Scleritis

By: Veronica Jones
Duke Eye Center





Dislocated IOL in Aniridia Eye

By: John Leo
Rajan Eye Care
Hospital Pvt Ltd



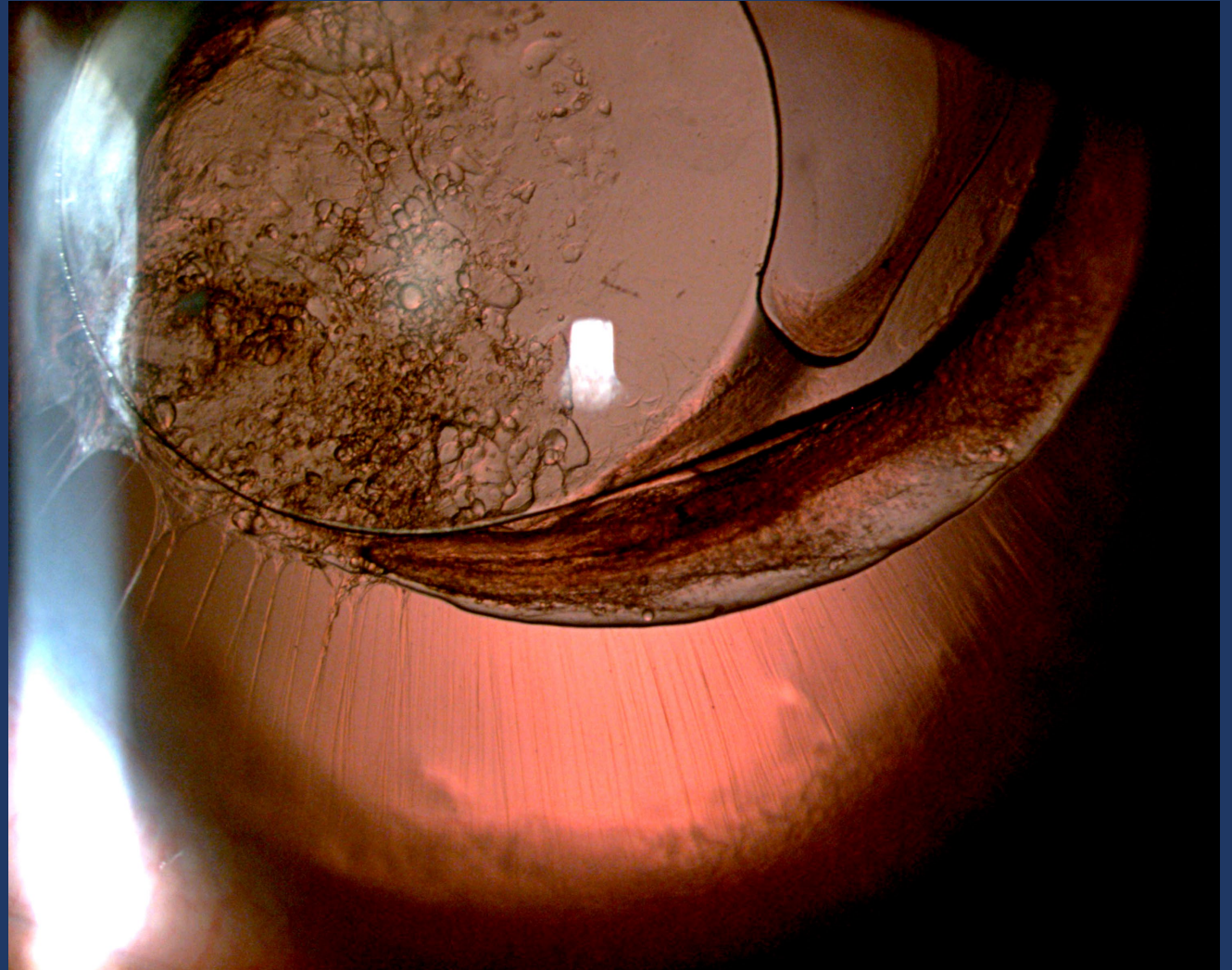

Corneal Nerves

By: Denice Barsness
California Pacific
Medical Center Dept. of
Ophthalmology



Silicone Oil Droplet in Anterior Chamber

By: Darrin A. Landry,
CRA, OCT-C
Eyecare Medical
Group



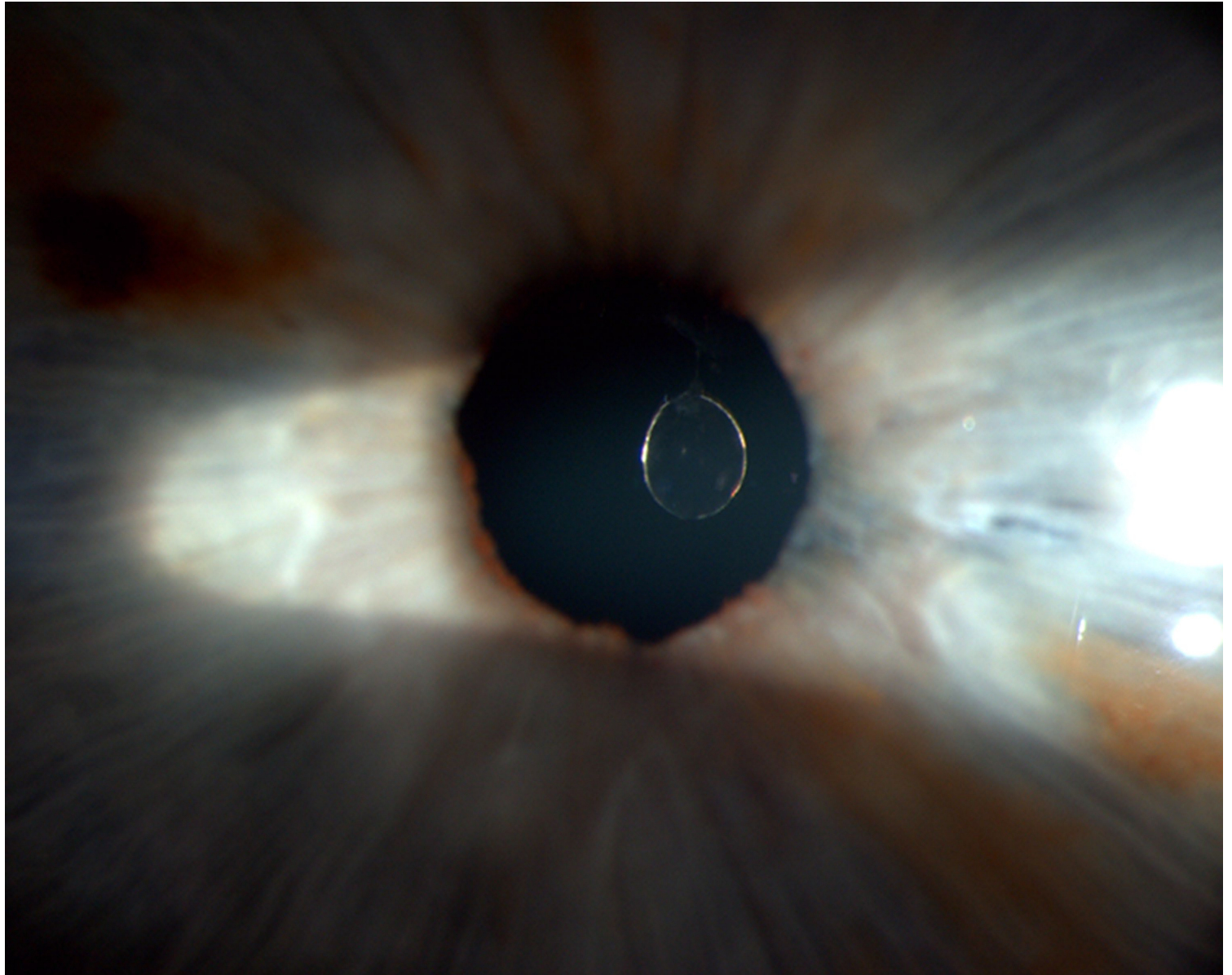

Surgical Photography





Zepto Open Sky Capsulotomy

By: Mark C.
Vital, M.D.
Houston Eye
Associates



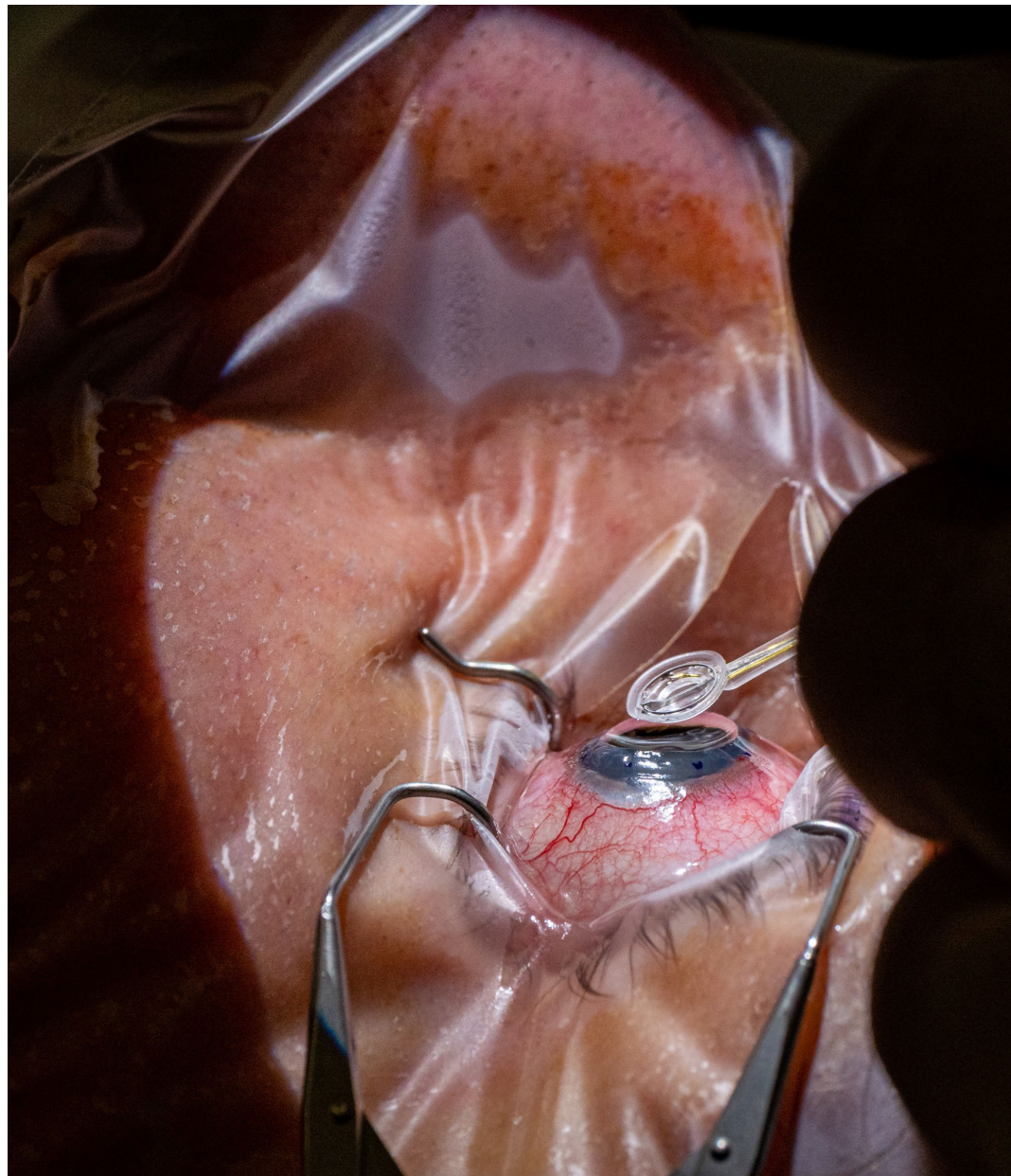

The Eye as Art



The Galactic Eye

By: Prasanna Venkatesh
Ramesh

Mahathma Eye Hospital Private
Limited





Mutton Fat

By: Denice Barsness
California Pacific
Medical Center Dept.
of Ophthalmology



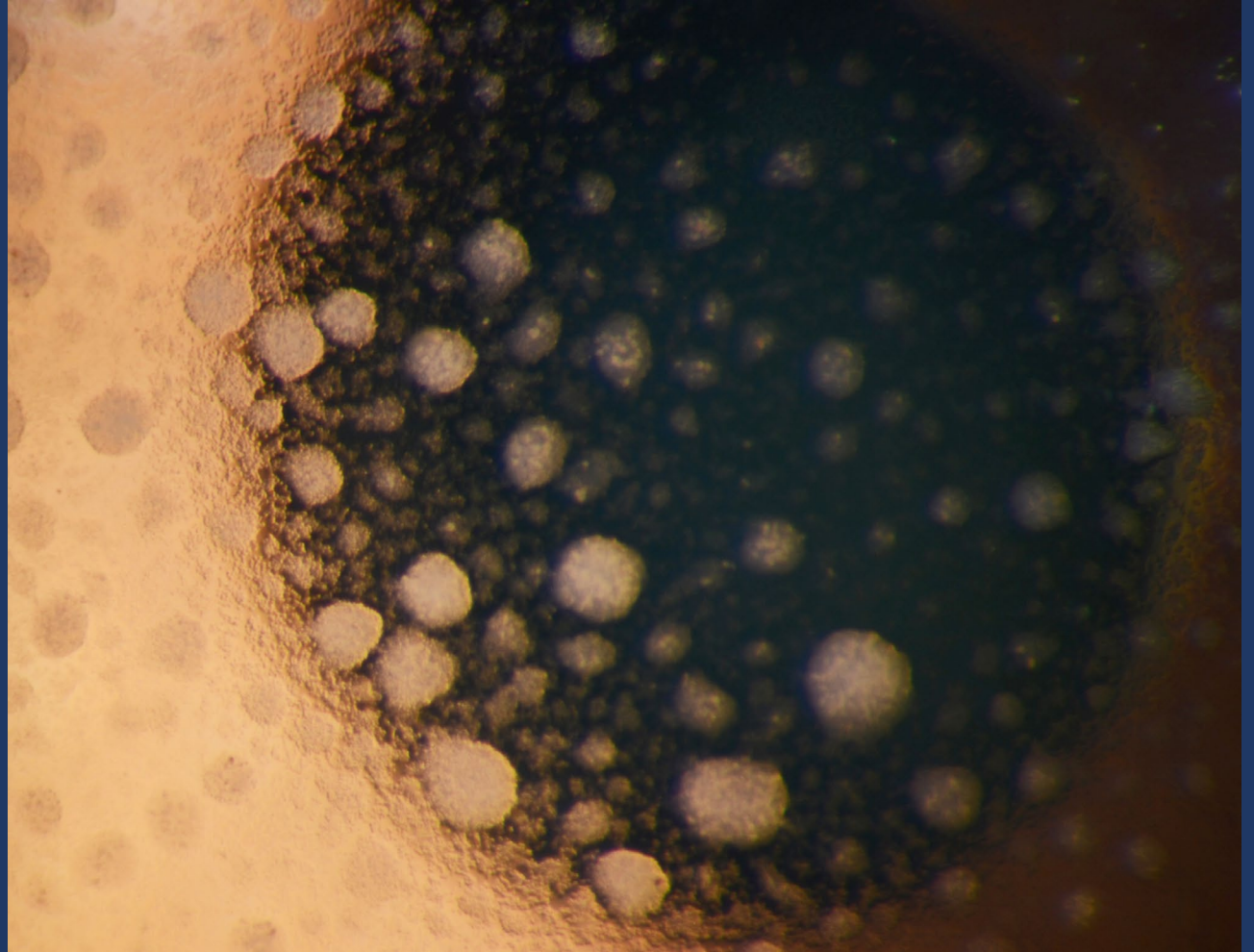

Fovea

By: Darrin A.
Landry, CRA,
OCT-C
Eyecare Medical
Group





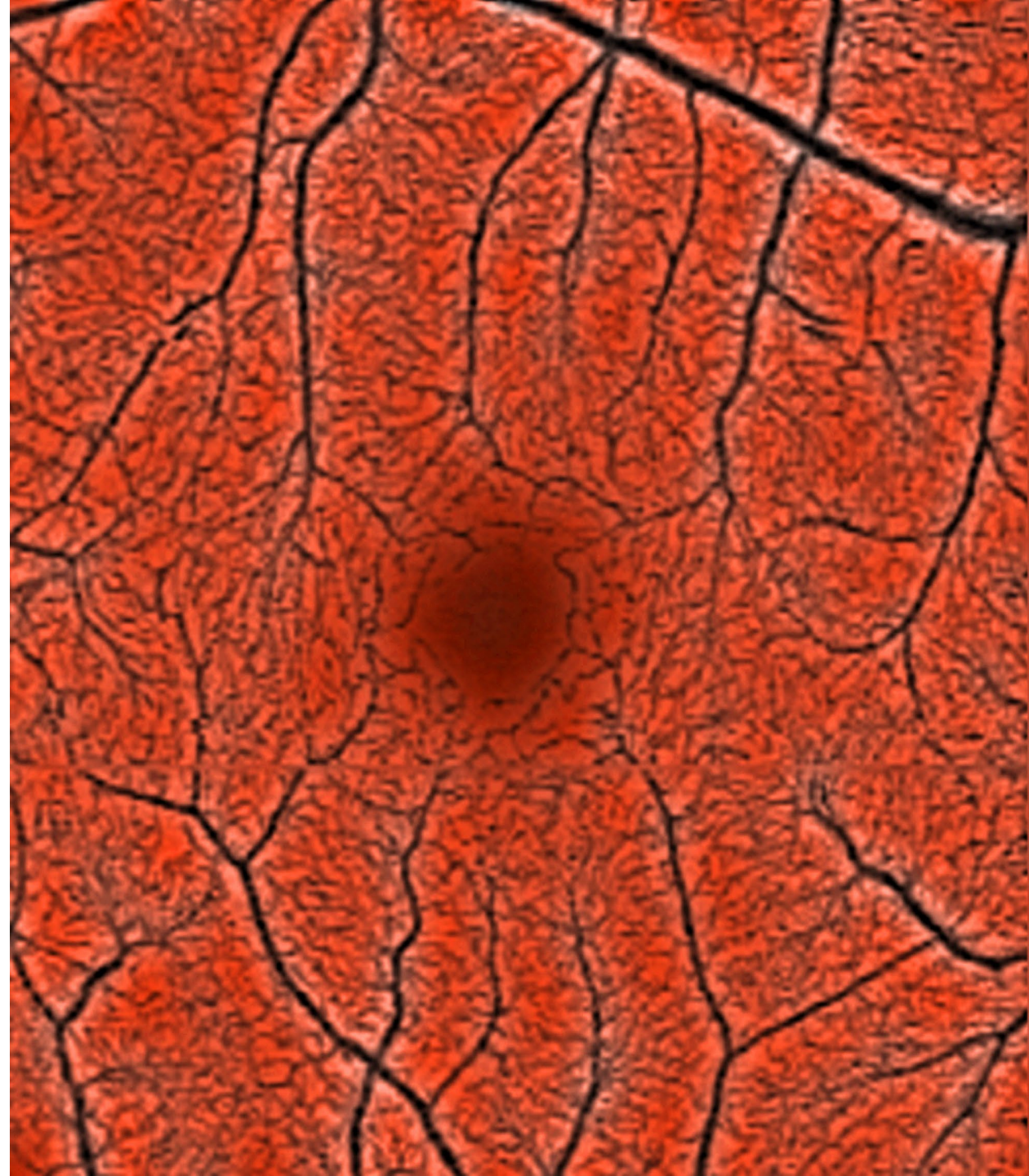

The Optic Nerveheads

Diagnosis: Rockeyetis

By: Sarah S Skiles
University of Iowa
Hospitals and Clinics



Ultra-Widefield Imaging $>60^\circ$
(all modalities)

RP
By: Tracey
Troszak
Henry Ford
Health System



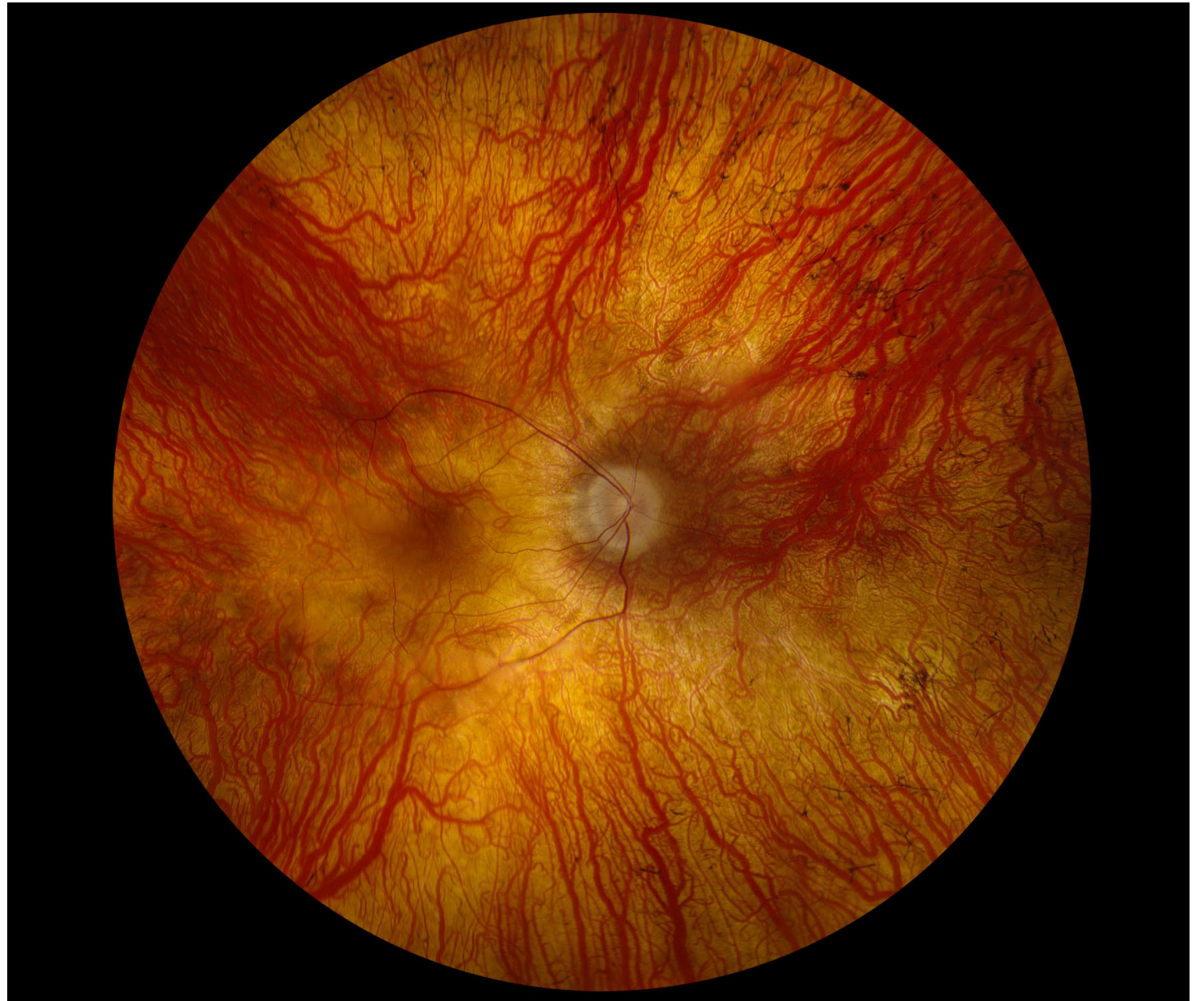

RDH12 Mutation

By: Sean Grout,
OCT-C
UNC Hospital



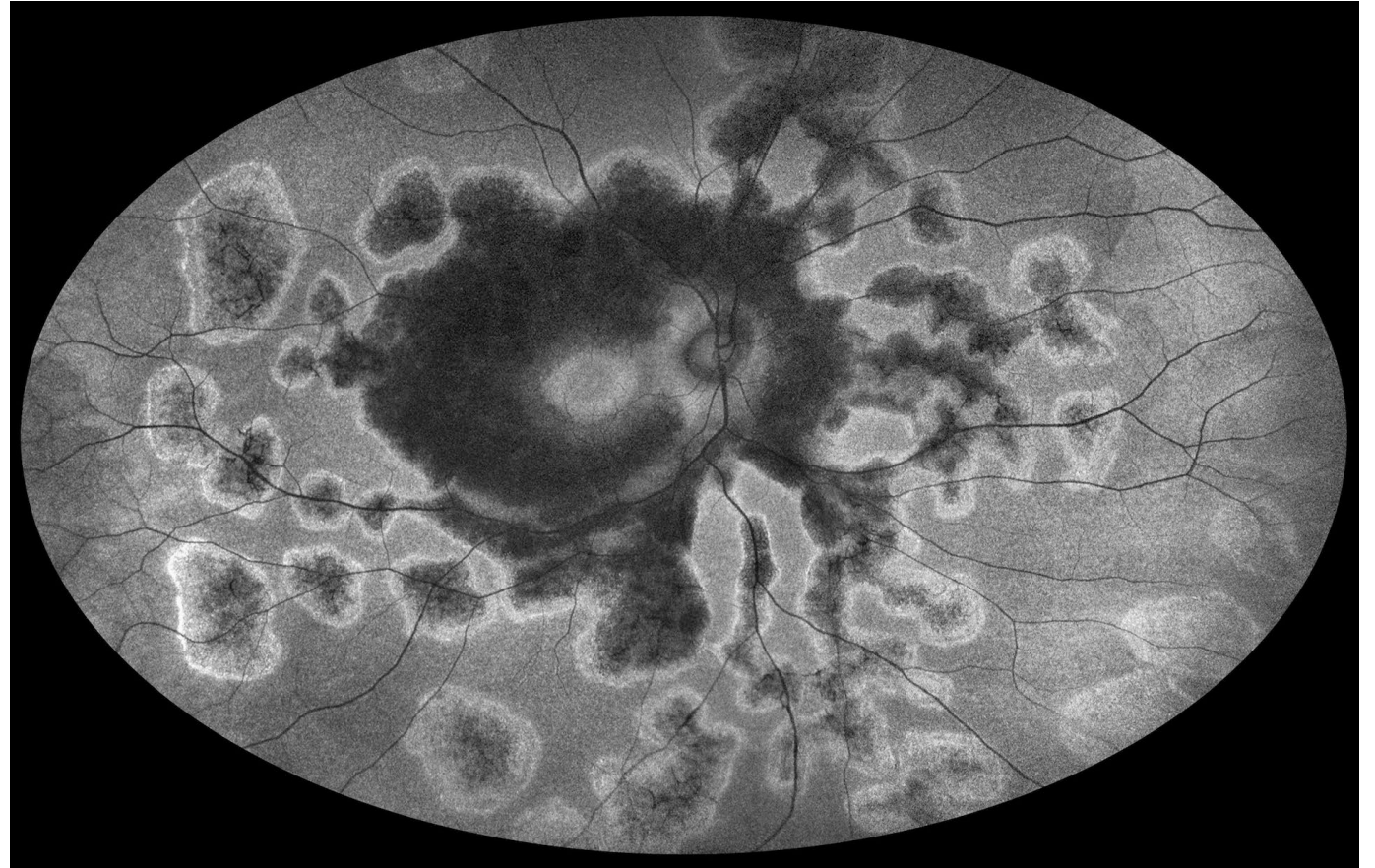

Pigmented Paravenous Retinochoroidal Atrophy

By: Sean Grout, OCT-C
UNC Hospital



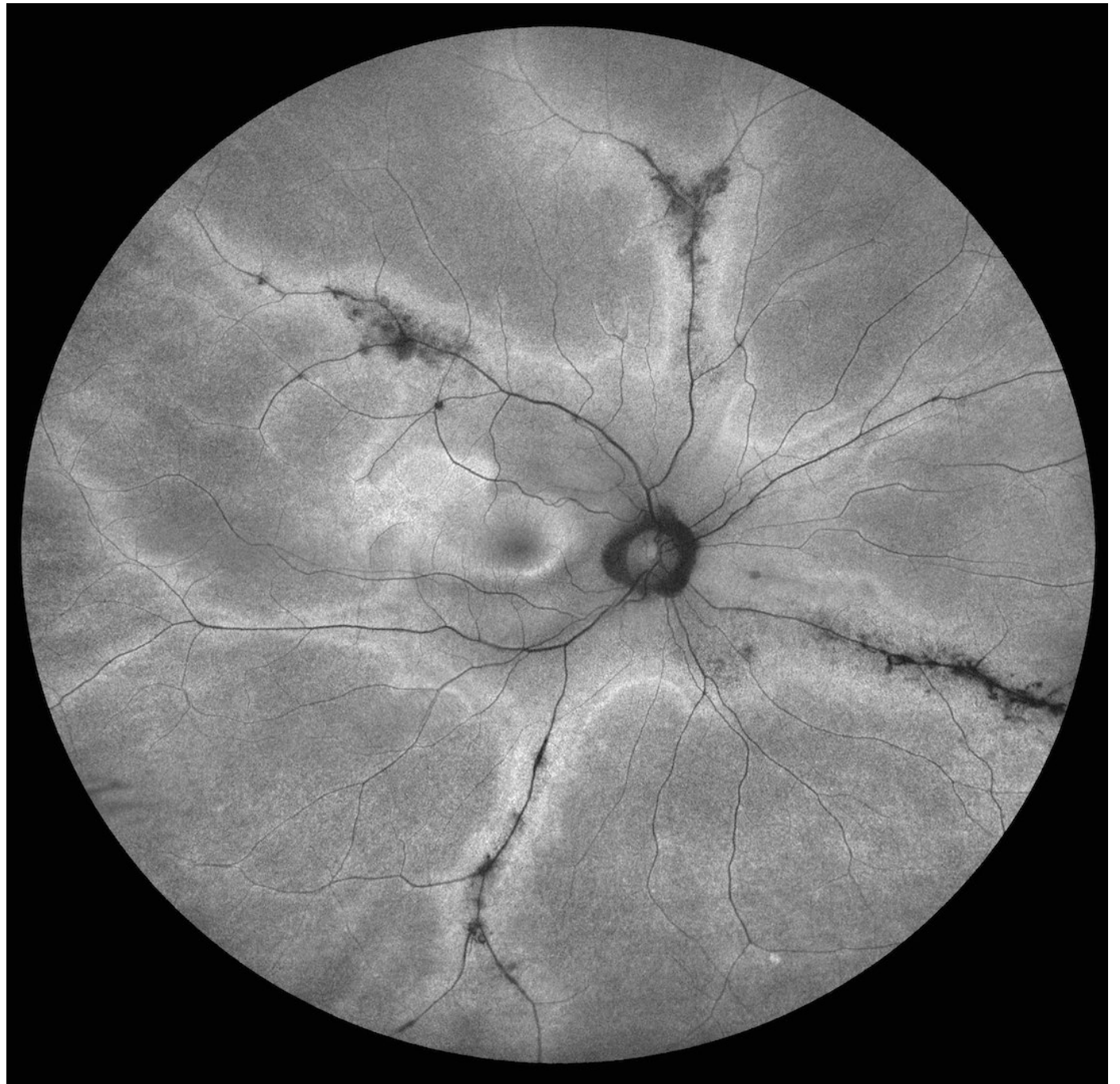

Gaucher's Disease

By: Sean Grout,
OCT-C
UNC Hospital

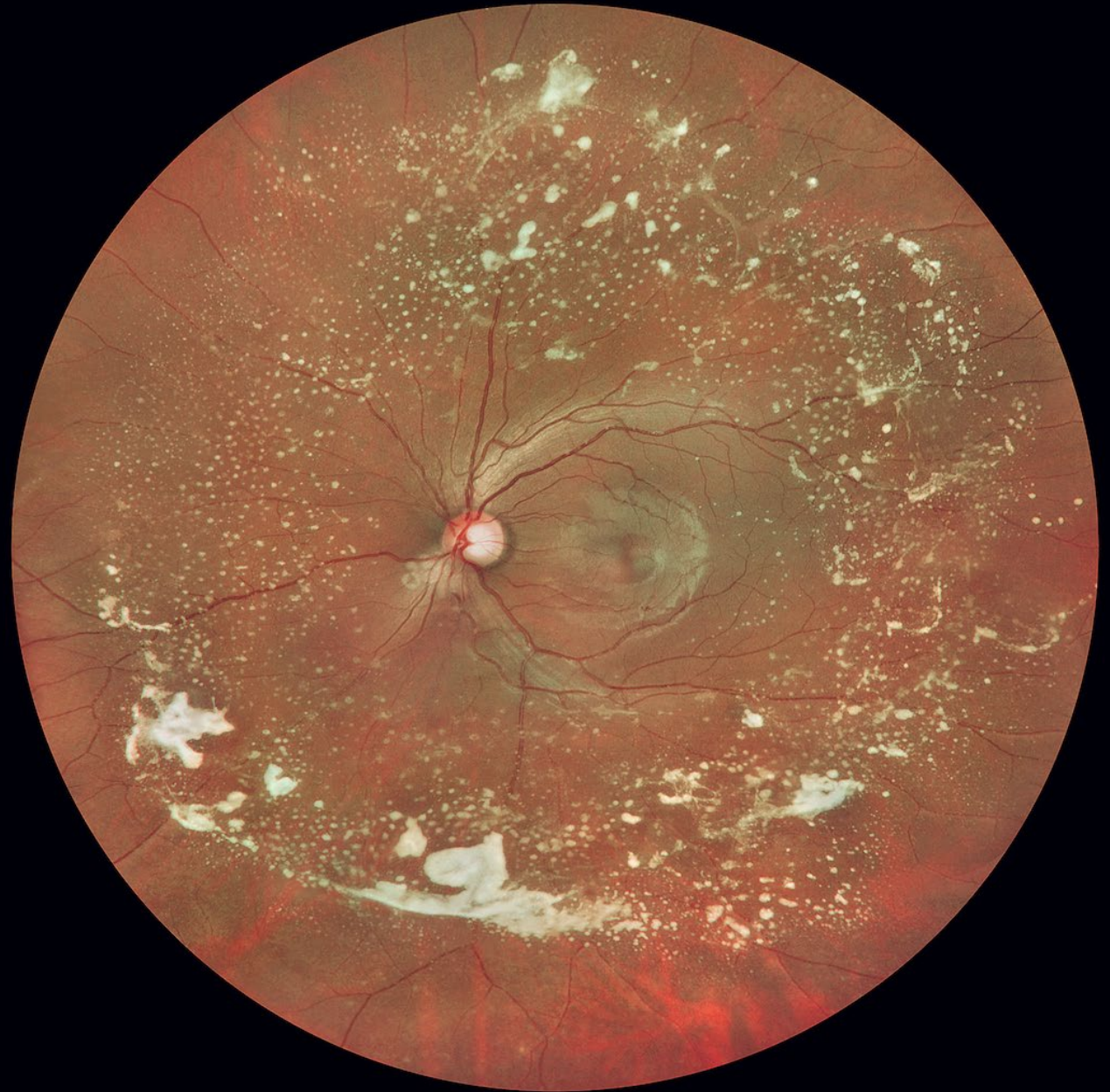

PDR

By: Bradley Stern
Henry Ford Health
System



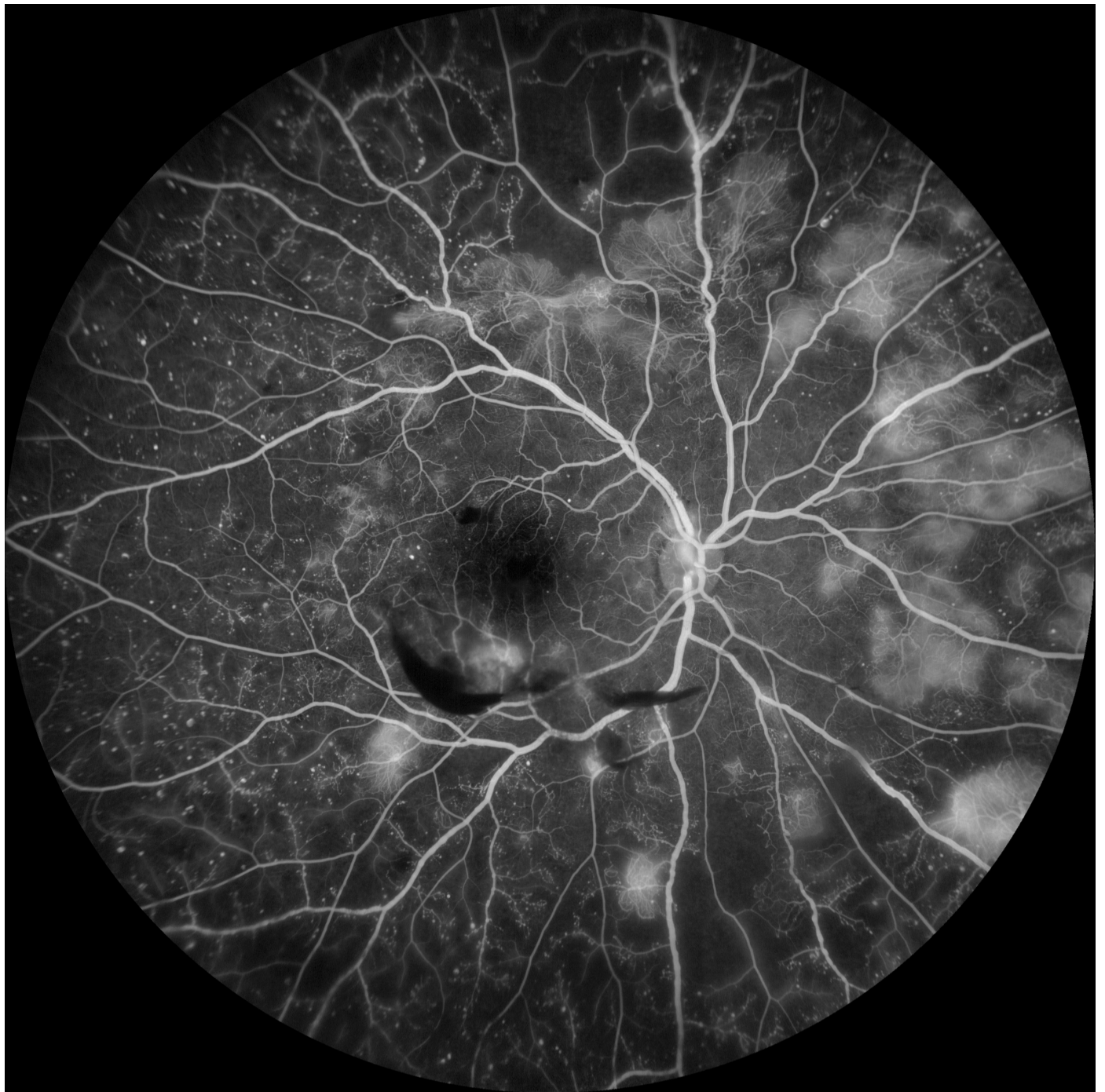

BEST OF SHOW:
Necrotizing Scleritis
By: Veronica Jones
Duke Eye Center





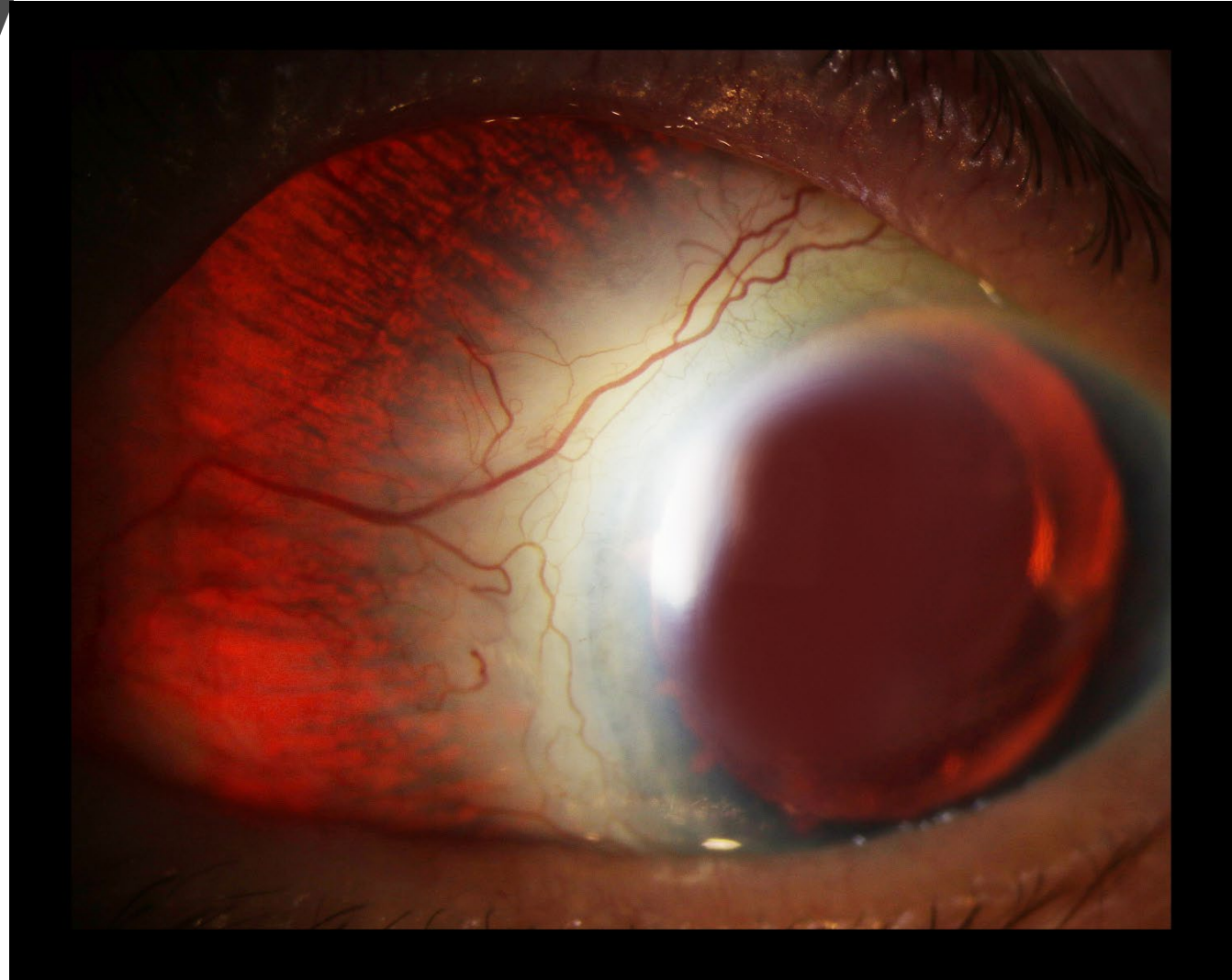

OPHTHALMIC
PHOTOGRAPHERS'
SOCIETY
EYE IMAGING EXPERTS

